

Original Investigation

DOI: 10.5137/1019-5149.JTN.44294-23.3



Received: 06.05.2023 Accepted: 03.11.2023

Published Online: 13.06.2024

Is It Meaningful and Necessary to Avoid the Seventh Cervical Vertebra in Long Level Cervical Fusion?

Jung Jae LEE¹, Hong Kyung SHIN², Sang Ku JUNG³, Su Bum LEE⁴, Tae Kyu LEE¹, Jin Hoon PARK²

¹The Catholic University of Korea, Uijeongbu St. Mary's Hospital, Department of Neurological Surgery, Uijeongbu, Republic of Korea ²Asan Medical Center, University of Ulsan College of Medicine, Department of Neurosurgery, Seoul, South Korea ³University of Ulsan College of Medicine, Gangneung Asan Hospital, Department of Emergency Medicine,Gangneung, Korea ⁴Korea University Medicine, Department of Neurosurgery, Seoul, South Korea

Corresponding author: Jin Hoon PARK 🖂 jhpark@amc.seoul.kr

ABSTRACT

AIM: To compare the clinical and radiological results of patients who underwent multilevel posterior cervical fusion (PCF) with different end levels (C6 or C7).

MATERIAL and METHODS: We collected radiographs and clinical results of all subjects who underwent 3 level or more PCF for degenerative disease from May 2012 to December 2020. Based on the location of the end of fusion during surgery, patients were divided into C6 (group 1) and C7 patients (group 2). The clinical and radiological results of both groups were compared over two years.

RESULTS: A total of 52 patients met the inclusion criteria of this study (21 in group 1 and 31 in group 2). The clinical results demonstrated a statistically significant difference with respect to a lower neck visual analog scale score in group 1 than in group 2 at the last follow-up (p=0.03). With regard to the radiological results, the C2–C7 sagittal vertical axis showed significantly greater values in group 2 than in group 1 at the final follow-up (p=0.02). For thoracic kyphosis (TK), group 2 had lower TK values than group 1 (p=0.03), and the T9 spinopelvic inclination was significantly greater in group 2 than in group 1 (p=0.01).

CONCLUSION: In this study, aggravation of cervical kyphosis and neck pain was observed when C7 was included in multilevel PCF surgery. The inclusion of C7 also affected the thoracolumbar parameters and global spine alignment.

KEYWORDS: Cervical spine, Extended fusion, C7, C6, Spinal curvatures, Spinal fusion

ABBREVIATIONS: PCF: Posterior cervical fusion, BMD: Bone marrow density, CL: Cervical lordosis, SA: Segmental angle, SVA: Sagittal vertical axis, TK: Thoracic kyphosis, LL: Lumbar lordosis, PL: Plumb line, SPI: Spinopelvic inclination, IRB: Institutional review board, NDI: Neck disability index, VAS: Visual analog scale

INTRODUCTION

Multilevel degenerative cervical pathologies or deformities can be attributed to posterior cervical fusion (PCF) and decompression procedures, which are increasingly performed at advanced ages (5,19,22,34). However, considering the surgical extent of multilevel PCF, inclusion of the C7 vertebra can be risky. Furthermore, some surgeons have noted that multilevel instruments ending at C7 can be associated with an elevated risk of adjacent segmental degeneration (7,8,14,24,32). The C7 vertebra is anatomically unique: it not only marks the transition from the dynamic cervical segment to a relatively rigid thoracic segment of the spine but also represents the point at which cervical lordosis (CL) reverses into thoracic kyphosis (TK) (2,11). The C7 spinous

Jung Jae LEE © : 0000-0002-1887-0069 Hong Kyung SHIN © : 0000-0001-8182-3321 Sang Ku JUNG © : 0000-0002-9606-0440
 Su Bum LEE
 Image: 0000-0003-4732-8137

 Tae Kyu LEE
 Image: 0000-0003-0784-3740

 Jin Hoon PARK
 0000-0002-0903-3146

process is unique compared with superior spinous processes including the C6 spinous process because it is associated with a very important anatomical function, namely, the attachement of the trapezius and rhomboid muscles, which are connected to the scapula (28). Some studies have reported that axial pain can be prevented by excluding C7 during laminoplasty (12,13). However, to date, few studies that deal with avoiding C7 in multistage PCF surgery are available; hence, the issue remains unclear.

In this study, clinical and radiological results were compared among patients who underwent multilevel PCF with different end levels (at the C6 or C7 vertebra).

MATERIAL and METHODS

Demographic Data

Data from all patients who underwent PCF for degenerative disease, corresponding to level 3 or more, including at least two years of postoperative follow-up data from May 2012 to December 2020 were collected from a consolidated radiographic and clinical database. The inclusion criteria were as follows: 1) Screw fixation including multilevel (≥3) PCF without the addition of C1 screws or the occiput; 2) preoperative degenerative cervical disease warranting cervical fusion; 3) minimum follow-up period of two years with complete clinical and radiologic data; 4) no prior cervical spinal surgery; and 5) no history of combined surgery (e.g., anterior cervical disectomy fusion). The exclusion criteria were as follows 1) cervical spinal infections; 4) prior cervical spinal surgery; and 5) an ossified posterior longitudinal ligament.

Patients were divided into two groups: group 1 (fusions ending at C6) and group 2 (fusions ending at C7).

Differences in the PCF levels, number of laminectomies, and demographic variables such as age, gender, past smoking history, body mass index (BMI), underlying diseases (hypertension and diabetes), and bone mineral density (BMD, T-score) were examined and compared between the two groups to determine risk.

Clinical conditions before surgery and surgery outcomes (immediately after surgery and 24 months postoperatively) were compared among all patients in the two groups. The factors used to assess clinical outcomes were the visual analog scale (VAS) score for neck and arm pain and the Neck Disability Index (NDI) to evaluate the patient's quality of life. If the patients had difficulty completing written questionnaires during outpatient visits, investigations were conducted orally or over the phone.

Surgical Procedure

Cervical pedicle screw (CPS) implantation was performed in all patients who underwent PCF. The safety and efficacy of CPS implantation, even with a free-hand technique for several challenging spinal diseases, including cervical spinal degenerative disease, have been demonstrated in several studies (6,10,15,21,29,30). Moreover, the safety and efficacy of subaxial CPS implantation have also been validated in several occasions (20,27,29). Most CPS insertions have been performed using the free-hand technique; however, in cases of difficult insertions, a lateral mass screw or skip screw technique has been performed (16,35). Following surgery, the patient's head position was changed by moving the remote-controlled table head segment to create the ideal curvature before rod fixation (1).

Radiologic Evaluation

Radiographic measurements were performed using lateral cervical and whole spine radiography. The Cobb method was used to evaluate kyphosis following measurement of cervical lordosis (CL), thoracic kyphosis (TK), lumbar lordosis (LL), and segmental lordosis (SL) in the surgical area (9). To confirm the cervical spine parameters, the T1 slope, CL, and SL, we measured the CL (the angle of the sagittal Cobb between the C2 and C7 vertebrae) and SL (the angle between two of the cranial endplates of a superior vertebra and caudal endplates of an inferior vertebra in the surgical segment) using the Cobb angle and the T1 slope (the angle between the upper extension of T1 and the horizontal baseline).

The cervical spine alignment was measured along the C2–C7 sagittal vertical axis (SVA). The distance between C2 and C7 was used to measure the C2–C7 SVA (Figure 1A). The thoracolumbar parameters including TK (Cobb angle measurement between T5–12), LL (Cobb angle measurement between L1–S1), and mismatch between pelvic incidence and LI were also measured (Figure 1B).

The C7 plumb line (PL) and T9 spinopelvic inclination (SPI) were determined to evaluate global alignment. The distance between the C7 body line and the upper posterior edge of the sacrum was measured to determine the C7 PL, and the angle between the vertical line and the line connecting the T9 vertebral center and the femoral head axis depicted the T9 SPI (Figure 1C) (26).

Assessment of all spine parameters was conducted preoperatively, immediately postoperatively, six months postoperatively, and two years postoperatively. The probability of the development of distal junctional kyphosis (DJK) in all groups was also compared and analyzed. DJK was defined as an angular change of less than 10° at the distal disk level from the end of the fusion construct between the baseline level and the last follow-up (31).

Statistical Analysis

Continuous variables are reported using the mean±standard deviation, and categorical variables are reported using frequencies or percentages. The statistical significance of the difference between radiological and clinical results was confirmed using unpaired Student's t-tests or the Mann-Whitney U test to compare continuous variables and the Chi-square test or Fisher's exact test for categorical variables. The relationship between various parameters and the changes with respect to these parameters are described using linear regression. The SPSS Statistics for Windows, version 17.0 (IBM Corp., Armonk, NY, USA) was used for the statistical

analyses. A p-value<0.05 was considered to indicate statistical significance.

Statement of Ethics

This study was approved by the institutional review board of our institution: Samsung Medical Center Institutional Review Board (IRB No.2022-10-009; Date: November 08, 2022)

RESULTS

Demographics and Clinical Outcomes

Fifty-two patients met the inclusion criteria and were included in the study; group 1 and group 2 included 21 and 31 patients, respectively. Serious complications such as neuromuscular and spinal cord injury, hematoma formation, instrumentrelated complications (e.g., screw misplacement and a broken

Table I: Patient Demographics in the Two Study Groups

screw and rod), and wound infections were uncommon in all the patients. Group 1 and group 2 did not differ significantly with respect to the differences in the PCF level, number of laminectomies, patient age or sex, underlying disease, BMD, BMI, or smoking history (Table I).

Clinical outcomes indicated that the preoperative and immediately postoperative neck VAS and NDI scores in group 2 were lower than those group 1. However, the differences were not significant. During the final follow-up, the neck VAS scores in group 1 were statistically significantly lower than those in group 2 (p=0.03, Table II).

Radiologic Outcomes

The two groups did not differ significantly with respect to the preoperative cervical, thoracic, and global spinal alignment parameters. With respect to the cervical spine parameters,

Group (caudal fixation) 1 (C6 fusion end, n=21) 2 (C7 fusion end, n=31) p-value Mean age (years) $\pm \pm SD$ 62.15 ± 9.50 60.52 ± 10.41 0.61 Sex (M/F) 18/3 25/60.86 Fusion level (n) ± SD 4.00 ± 0.80 3.85 ± 0.97 0.51 Number of laminectomies (n) ± SD 2.66 ± 0.65 2.83 ± 0.77 0.41 23.8 41.9 0.18 Hypertension (%) Diabetes mellitus (%) 14.2 32.2 0.14 47.6 41.9 0.69 Smoking (%) Body mass index 23.84 ± 3.69 24.75 ± 3.19 0.48 -1.38 ± 1.69 -1.49 ± 1.72 0.81 Bone marrow density 0.04 §DJK development, n (%) 1 (4.76) 8 (25.8)

†SD: standard deviation; **§DJK:** distal junctional kyphosis.

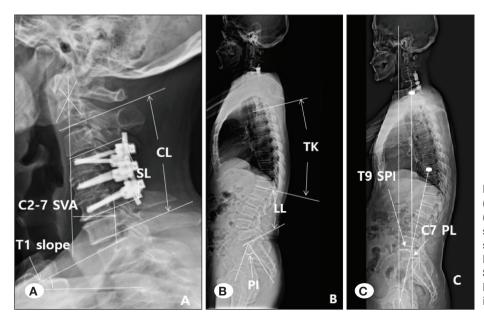

Figure 1: Measurement of cervical (A) and thoracolumbar parameters (B) and global spine alignment (C) on standard lateral cervical and whole spine radiographs. CL, C2 to C7 cervical lordosis (C2–C7); SL, segment lordosis; SVA, sagittal vertical axis; TK, thoracic kyphosis; LL, lumbar lordosis; PI, pelvic incidence; SPI, spinopelvic inclination. group 2 had smaller C2–C7 SVA values than group 1 immediately postoperatively; however, at the final follow-up, group 1 showed significantly lower values than those in group 2 (p=0.02; Table III, Figure 2A).

In terms of the thoracolumbar parameters, group 2 demonstrated significantly greater TK angles than group 1 immediately postoperatively (p=0.04); however, the angles became similar in both groups at six months, and by the last follow-up, group 2 demonstrated significantly smaller TK angles (p=0.03, Table IV, Figure 2B).

With respect to global spine alignment, group 1 had larger values for the T9 SPI than group 2 immediately postoperatively; however, at six months, the values became similar, and

during the last follow-up, group 2 demonstrated statistically significantly higher values (p=0.01, Figure 2C, Table IV).

In addition, there were significantly more patients with DJK in group 2 than in group 1 (4.76% vs. 25.8%, p=0.04; Table I).

DISCUSSION

In this study, the clinical radiographic results at two years with and without the inclusion of C7 in PCF were compared. The C7 vertebra represents an anatomical transition point from the dynamic cervical spine to the relatively rigid thoracic spine and the reversal of CL to TK (11). Thus, to ensure biomechanical stability, familiarity with different instrumental modalities in the transitional cervicothoracic junction is warranted (23).

Table II: Comparison of Clinical Results for Each Period in the Two Study Groups

Group (caudal fixation)	1 (C6 fusion end, n=21)	2 (C7 fusion end, n=31)	p-value
§VAS score (neck)			
Pre-surgery	7.69 ± 1.31	7.11 ± 2.02	0.60
Immediately post-surgery	3.52 ± 2.31	2.35 ± 1.72	0.06
2 years post-surgery	1.80 ± 1.74	2.94 ± 1.63	0.03
/AS score (arm)			
Pre-surgery	7.04 ± 2.17	7.45 ± 1.74	0.46
Immediately post-surgery	3.00 ± 2.32	3.12 ± 2.32	0.84
2 years post-surgery	2.52 ± 1.69	3.45 ± 2.32	0.12
NDI score			
Pre-surgery	29.12 ± 10.82	26.48 ± 11.20	0.33
Immediately post-surgery	14.40 ± 9.92	11.74 ± 8.30	0.23
2 years post-surgery	9.90 ± 7.30	12.37 ± 8.35	0.19

§VAS: visual analog scale; **‡NDI:** neck disability index.

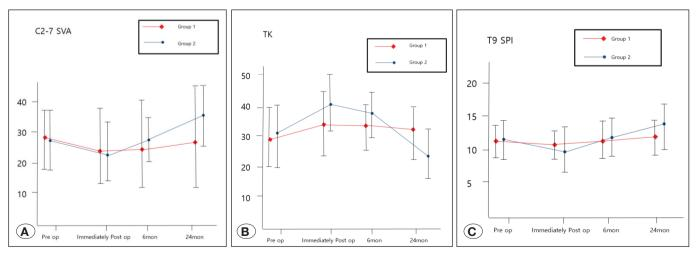

Figure 2: Graph showing the C2–C7 SVA (mm) (A), TK (degree) (B), and T9 SPI (degree) (C) preoperatively, immediately postoperatively, and 6 and 24 months postoperatively in each group. SVA: sagittal vertical axis; TK: thoracic kyphosis; SPI: spinopelvic inclination.

Table III: Comparison of Cervical Parameters Between Each Group

Group (caudal fixation)	1 (C6 fusion end, n = 21)	2 (C7 fusion end, n = 31)	p-value
T1 slope			
Pre-surgery	26.04 ± 8.92	23.14 ± 8.24	0.17
Immediately post-surgery	29.07 ± 8.00	31.92 ± 7.89	0.20
6 months post-surgery	28.96 ± 6.78	29.12 ± 7.04	0.92
2 years (last follow-up)	26.41 ± 8.55	24.68 ± 7.34	0.37
*CL			
Pre-surgery	9.31 ± 8.04	7.80 ± 7.22	0.42
Immediately post-surgery	16.96 ± 8.67	18.25 ± 9.79	0.57
6 months post-surgery	15.00 ± 9.70	15.96 ± 8.32	0.70
2 years (last follow-up)	11.81 ± 8.77	8.37 ± 7.24	0.08
§SL			
Pre-surgery	7.56 ± 8.11	5.65 ± 7.05	0.30
Immediately post-surgery	12.18 ± 6.63	13.05 ± 8.97	0.65
6 months post-surgery	11.52 ± 7.31	11.74 ± 8.25	0.92
2 years (last follow-up)	9.37 ± 6.29	9.08 ± 8.21	0.87
C2-7 II SVA			
Pre-surgery	27.83 ± 10.10	27.52 ± 10.55	0.90
Immediately post-surgery	26.11 ± 12.19	25.05 ± 9.20	0.72
6 months post-surgery	26.16 ± 14.16	28.78 ± 8.70	0.41
2 years (last follow-up)	27.05 ± 17.23	34.84 ± 10.46	0.02

*CL: Cervical lordosis; **§SL:** Segmental lordosis, **IISVA:** Sagittal vertical axis.

Table IV: Comparison of Thoracolumbar and Global Spine Parameters Between Each Group

Group (caudal fixation)	1 (C6 fusion end, n = 21)	2 (C7 fusion end, n = 31)	p-value
C7 plumb line			
Pre-surgery	41.93 ± 26.51	38.79 ± 18.80	0.62
Immediately post-surgery	13.76 ± 13.00	8.71 ± 14.12	0.19
6 months post-surgery	14.76 ± 13.02	17.71 ± 24.01	0.60
2 years (last follow-up)	29.99 ± 31.60	43.65 ± 26.06	0.07
тк			
Pre-surgery	29.42 ± 9.48	30.90 ± 9.73	0.59
Immediately post-surgery	34.52 ± 9.67	40.06 ± 9.04	0.04
6 months post-surgery	33.42 ± 9.45	36.87 ± 9.75	0.21
2 years (last follow-up)	30.52 ± 9.28	24.87 ± 9.24	0.03

Table IV: Cont.

Group (caudal fixation)	1 (C6 fusion end, n = 21)	2 (C7 fusion end, n = 31)	p-value
<u>}LL</u>			
Pre-surgery	49.04 ± 13.13	52.74 ± 7.00	0.19
Immediately post-surgery	45.18 ± 11.73	48.51 ± 4.71	0.15
6 months post-surgery	46.00 ± 10.29	49.45 ± 5.51	0.22
2 years (last follow-up)	48.66 ± 12.93	53.16 ± 7.83	0.12
19 †SPI			
Pre-surgery	11.31 ± 2.33	11.57 ± 2.74	0.72
Immediately post-surgery	10.53 ± 2.32	9.93 ± 2.95	0.42
6 months post-surgery	11.19 ± 2.23	11.68 ± 2.88	0.51
2 years (last follow-up)	11.27 ± 2.40	12.78 ± 3.32	0.01
PI-LL mismatch			
Pre-surgery	2.68 ± 15.34	0.00 ± 9.23	0.39
Immediately post-surgery	6.59 ± 13.98	4.15 ± 7.84	0.52
6 months post-surgery	5.78 ± 12.83	3.28 ± 8.64	0.41
2 years (last follow-up)	3.06 ± 15.27	-0.36 ± 9.46	0.28

*TK: Thoracic kyphosis; SLL: Lumbar lordosis; †SPI: Spinopelvic inclination; II PI: Pelvic incidence.

Although laminectomy and multilevel PCF are known as the standard techniques, the outcomes of posterior fusion including C7 remain controversial.

In this study, the group that underwent PCF surgery with the inclusion of C7 showed an increase in C2–C7 SVA and complained of neck pain two years postoperatively. Kato *et al.* reported that the proportion of patients experiencing axial pain after surgery was similar in a group of patients with muscle attachments to C7 and a group of patients in whom the muscle attachments to C7 were not preserved (17). Furthermore, other studies have reported that groups with preserved muscle attachements to C7 showed higher incidences of initial axial neck pain, ranging from 15–56% compared with 49–86% in group without perserved muscle attachements to C7 (4,12,13). According to the findings of Kennamer et al., poor cervical spine alignment can predict poor clinical outcomes as well as the need for revision surgery (18).

With regard to the thoracolumbar parameters and global spine alignment, at the last follow-up, smaller TK and a larger T9 SPI, LL, and C7 plumb lines were observed in group 2, and statistically significant values were found only in TK and the T9 SPI in this study. Many studies have demonstrated a close resemblance between cervical and thoracic spine alignment (3,25). This study demonstrated a statistically significant correlation between the T9 SPI and C2–C7 SVA values between six months and two years (last follow-up) postoperatively (r=0.39, p=0.04, Figure 3).

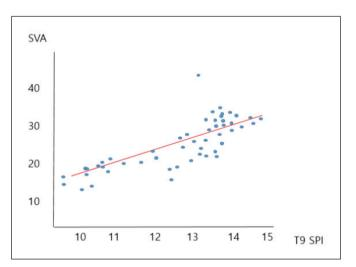

Figure 3: Correlation between changes in the C2–C7 SVA and T9 SPI between 6 months and 2 years after surgery in 52 patients who underwent PCF. **SVA:** sagittal vertical axis; **SPI:** spinopelvic inclination; **PCF:** posterior cervical fusion.

Although larger values were observed in group 2 in the LL and C7 plumb lines, no statistically significant differences were observed. However, group 2 demonstrated higher T9 SPI values. The overall balance and trunk tilt of the sagittal spine were assessed using the T9 SPI (33). Only 52 patients with three or more fusion levels were included in this study. Further studies using more patients and more levels are warranted.

There are several limitations to this study. First, few patients were included. Second, this study was conducted retrospectively. Third, owing to the improvement in their clinical status, some patients did not comply with the outpatient follow-up visits, which could have led to selection bias.

CONCLUSION

In this study, aggravation of cervical kyphosis (C2–7 SVA) and neck pain was confirmed following the inclusion of C7 in multisegmental PCF surgery, which also affected TK and global spine alignment (T9 SPI). Thus, the findings of this study suggest that the inclusion of C7 during PCF surgery should be avoided.

Conflicts of Interest: The authors declare no conflict of interest with respect to the materials or methods used in this study or the findings specified in this paper.

ACKNOWLEDGMENTS

Thank individuals who contributed to the study or manuscript preparation but who do not fulfill all the criteria of authorship.

AUTHORSHIP CONTRIBUTION

Study conception and design: JHP

Data collection: JHP, JJL

Analysis and interpretation of results: JHP, JJL, TKL

Draft manuscript preparation: SBL, SKJ, HKS

Critical revision of the article: JHP, JJL, HKS

Other (study supervision, fundings, materials, etc...): JJL, HKS, TKL

All authors (JJL, HKS, SKJ, SBL, TKL, JHP) reviewed the results and approved the final version of the manuscript.

REFERENCES

- Ames CP, Blondel B, Scheer JK, Schwab FJ, Le Huec JC, Massicotte EM, Patel AA, Traynelis VC, Kim HJ, Shaffrey CI, Smith JS, Lafage V: Cervical radiographical alignment: Comprehensive assessment techniques and potential importance in cervical myelopathy. Spine (Phila Pa 1976) 38: S149-160, 2013. https://doi.org/10.1097/ BRS.0b013e3182a7f449
- Bayoumi AB, Efe IE, Berk S, Kasper EM, Toktas ZO, Konya D: Posterior rigid instrumentation of C7: Surgical considerations and biomechanics at the cervicothoracic junction. A review of the literature. World Neurosurg 111: 216-226, 2018. https:// doi.org/10.1016/j.wneu.2017.12.026
- Berthonnaud E, Dimnet J, Roussouly P, Labelle H: Analysis of the sagittal balance of the spine and pelvis using shape and orientation parameters. J Spinal Disord Tech 18:40-47, 2005. https://doi.org/10.1097/01.bsd.0000117542.88865.77
- Cho CB, Chough CK, Oh JY, Park HK, Lee KJ, Rha HK: Axial neck pain after cervical laminoplasty. J Korean Neurosurg Soc 47:107-111, 2010. https://doi.org/10.3340/jkns.2010.47.2.107

- Choi SH, Kang CN: Degenerative cervical myelopathy: Pathophysiology and current treatment strategies. Asian Spine J 14:710-720, 2020. https://doi.org/10.31616/asj.2020.0490
- Chon H, Park JH: Cervical vertebral body fracture with ankylosing spondylitis treated with cervical pedicle screw: A fracture body overlapping reduction technique. J Clin Neurosci 41: 150-153, 2017. https://doi.org/10.1016/j.jocn.2017.04.012
- Fayed I, Toscano DT, Triano MJ, Makariou E, Lee C, Spitz SM, Anaizi AN, Nair MN, Sandhu FA, Voyadzis JM: Crossing the cervicothoracic junction during posterior cervical decompression and fusion: Is it necessary? Neurosurgery 86: E544-E550, 2020. https://doi.org/10.1093/neuros/nyaa078
- Goyal A, Akhras A, Wahood W, Alvi MA, Nassr A, Bydon M: Should multilevel posterior cervical fusions involving C7 cross the cervicothoracic junction? A systematic review and metaanalysis. World Neurosurg 127:588-595 e585, 2019. https:// doi.org/10.1016/j.wneu.2019.03.283
- Harrison DE, Cailliet R, Harrison DD, Janik TJ, Holland B: Reliability of centroid, Cobb, and Harrison posterior tangent methods: which to choose for analysis of thoracic kyphosis. Spine (Phila Pa 1976) 26:E227-234, 2001. https://doi. org/10.1097/00007632-200106010-00002
- Heo Y, Lee SB, Lee BJ, Jeong SK, Rhim SC, Roh SW, Park JH: The learning curve of subaxial cervical pedicle screw placement: How can we avoid neurovascular complications in the initial period? Oper Neurosurg (Hagerstown) 17:603-607, 2019. https://doi.org/10.1093/ons/opz070
- 11. Hong JT, Yi JS, Kim JT, Ji C, Ryu KS, Park CK: Clinical and radiologic outcome of laminar screw at C2 and C7 for posterior instrumentation--review of 25 cases and comparison of C2 and C7 intralaminar screw fixation. World Neurosurg 73:112-118; discussion e115, 2010. https://doi.org/10.1016/j. surneu.2009.06.010
- Hosono N, Sakaura H, Mukai Y, Fujii R, Yoshikawa H: C3-6 laminoplasty takes over C3-7 laminoplasty with significantly lower incidence of axial neck pain. Eur Spine J 15:1375-1379, 2006. https://doi.org/10.1007/s00586-006-0089-9
- Hosono N, Sakaura H, Mukai Y, Yoshikawa H: The source of axial pain after cervical laminoplasty-C7 is more crucial than deep extensor muscles. Spine (Phila Pa 1976) 32:2985-2988, 2007. https://doi.org/10.1097/BRS.0b013e31815cda83
- 14. Ibaseta A, Rahman R, Andrade NS, Uzosike AC, Byrapogu VK, Ramji AF, Skolasky RL, Reidler JS, Kebaish KM, Riley LH, 3rd, Sciubba DM, Cohen DB, Neuman BJ: Crossing the cervicothoracic junction in cervical arthrodesis results in lower rates of adjacent segment disease without affecting operative risks or patient-reported outcomes. Clin Spine Surg 32:377-381, 2019. https://doi.org/10.1097/BSD.00000000000897
- 15. Jung YG, Jung SK, Lee BJ, Lee S, Jeong SK, Kim M, Park JH: The subaxial cervical pedicle screw for cervical spine diseases: The review of technical developments and complication avoidance. Neurol Med Chir (Tokyo) 60: 231-243, 2020. https://doi.org/10.2176/nmc.ra.2019-0189
- Karaikovic EE, Yingsakmongkol W, Gaines RW Jr: Accuracy of cervical pedicle screw placement using the funnel technique. Spine (Phila Pa 1976) 26:2456-2462, 2001. https://doi. org/10.1097/00007632-200111150-00012

- 17. Kato M, Nakamura H, Konishi S, Dohzono S, Toyoda H, Fukushima W, Kondo K, Matsuda H: Effect of preserving paraspinal muscles on postoperative axial pain in the selective cervical laminoplasty. Spine (Phila Pa 1976) 33:E455-459, 2008. https://doi.org/10.1097/BRS.0b013e318178e607
- Kennamer BT, Arginteanu MS, Moore FM, Steinberger AA, Yao KC, Gologorsky Y: Complications of poor cervical alignment in patients undergoing posterior cervicothoracic laminectomy and fusion. World Neurosurg 122: e408-e414, 2019. https:// doi.org/10.1016/j.wneu.2018.10.062
- 19. Kim GU, Chang MC, Kim TU, Lee GW: Diagnostic modality in spine disease: A review. Asian Spine J 14:910-920, 2020. https://doi.org/10.31616/asj.2020.0593
- Kim HB, Lee MK, Lee YS, Sohn JY, Jung SK, Park JH: An assessment of the medial angle of inserted subaxial cervical pedicle screw during surgery: Practical use of preoperative ct scanning and intraoperative X-rays. Neurol Med Chir (Tokyo) 57:159-165, 2017. https://doi.org/10.2176/nmc.oa.2016-0161
- Kim MW, Lee SB, Park JH: Cervical spondyloptosis successfully treated with only posterior short segment fusion using cervical pedicle screw fixation. Neurol Med Chir (Tokyo) 59: 33-38, 2019. https://doi.org/10.2176/nmc.tn.2018-0213
- Komotar RJ, Mocco J, Kaiser MG: Surgical management of cervical myelopathy: Indications and techniques for laminectomy and fusion. Spine J 6: 252S-267S, 2006. https:// doi.org/10.1016/j.spinee.2006.04.029
- Kreshak JL, Kim DH, Lindsey DP, Kam AC, Panjabi MM, Yerby SA: Posterior stabilization at the cervicothoracic junction: A biomechanical study. Spine (Phila Pa 1976) 27:2763-2770, 2002. https://doi.org/10.1097/00007632-200212150-00005
- 24. Labrum JTt, Khan I, Archer KR, Abtahi AM, Stephens BF 2nd: Lowest instrumented vertebra selection in posterior cervical fusion: Does cervicothoracic junction lowest instrumented vertebra predict mechanical failure? Spine (Phila Pa 1976) 46: E482-E490, 2021. https://doi.org/10.1097/ BRS.0000000000003819
- 25. Lee SH, Son ES, Seo EM, Suk KS, Kim KT: Factors determining cervical spine sagittal balance in asymptomatic adults: correlation with spinopelvic balance and thoracic inlet alignment. Spine J 15:705-712, 2015. https://doi. org/10.1016/j.spinee.2013.06.059
- Legaye J, Duval-Beaupere G: Sagittal plane alignment of the spine and gravity: A radiological and clinical evaluation. Acta Orthop Belg 71: 213-220, 2005

- 27. Oe S, Togawa D, Nakai K, Yamada T, Arima H, Banno T, Yasuda T, Kobayasi S, Yamato Y, Hasegawa T, Yoshida G, Matsuyama Y: The influence of age and sex on cervical spinal alignment among volunteers aged over 50. Spine (Phila Pa 1976) 40:1487-1494, 2015. https://doi.org/10.1097/ BRS.0000000000001071
- 28. Pal GP, Routal RV: The role of the vertebral laminae in the stability of the cervical spine. J Anat 188:485-489, 1996
- 29. Park JH, Jeon SR, Roh SW, Kim JH, Rhim SC: The safety and accuracy of freehand pedicle screw placement in the subaxial cervical spine: A series of 45 consecutive patients. Spine (Phila Pa 1976) 39:280-285, 2014. https://doi.org/10.1097/ BRS.00000000000133
- Park JH, Roh SW, Rhim SC: A single-stage posterior approach with open reduction and pedicle screw fixation in subaxial cervical facet dislocations. J Neurosurg Spine 23: 35-41, 2015. https://doi.org/10.3171/2014.11.SPINE14805
- 31. Passias PG, Vasquez-Montes D, Poorman GW, Protopsaltis T, Horn SR, Bortz CA, Segreto F, Diebo B, Ames C, Smith J, LaFage V, LaFage R, Klineberg E, Shaffrey C, Bess S, Schwab F: Predictive model for distal junctional kyphosis after cervical deformity surgery. Spine J 18: 2187-2194, 2018. https://doi. org/10.1016/j.spinee.2018.04.017
- 32. Schroeder GD, Kepler CK, Kurd MF, Mead L, Millhouse PW, Kumar P, Nicholson K, Stawicki C, Helber A, Fasciano D, Patel AA, Woods BI, Radcliff KE, Rihn JA, Anderson DG, Hilibrand AS, Vaccaro AR: Is it necessary to extend a multilevel posterior cervical decompression and fusion to the upper thoracic spine? Spine (Phila Pa 1976) 41:1845-1849, 2016. https://doi. org/10.1097/BRS.00000000001864
- 33. Schwab F, Lafage V, Patel A, Farcy JP: Sagittal plane considerations and the pelvis in the adult patient. Spine (Phila Pa 1976) 34:1828-1833, 2009. https://doi.org/10.1097/ BRS.0b013e3181a13c08
- 34. Wang MC, Kreuter W, Wolfla CE, Maiman DJ, Deyo RA: Trends and variations in cervical spine surgery in the United States: Medicare beneficiaries, 1992 to 2005. Spine (Phila Pa 1976) 34: 955-961; discussion 962-953, 2009. https://doi. org/10.1097/BRS.0b013e31819e2fd5
- 35. Yukawa Y, Kato F, Ito K, Horie Y, Hida T, Nakashima H, Machino M: Placement and complications of cervical pedicle screws in 144 cervical trauma patients using pedicle axis view techniques by fluoroscope. Eur Spine J 18: 1293-1299, 2009. https://doi.org/10.1007/s00586-009-1032-7