# Frontal Epidural Metastasis of Follicular Thyroid Carcinoma

# Frontal Epidural Folliküler Tiroid Kanseri Metastazı

Metin Güner, Arif Ösün, Engin Uçar, Neriman Gökden, Emek Özen

Dokuz Eylül University School of Medicine, Departments of Neurosurgery (MG,AÖ,EU), and Pathology (NG,EÖ), İzmir, Turkey

Abstract: Papillary-follicular thyroid carcinoma usually remains localized to the thyroid bed, and in cases of metastasis, almost always involves the lungs, bones, or liver. Brain metastasis is rare and there has been no reported case of epidural metastasis of thyroid carcinomas in the literature up to date. A frontal epidural mass lesion was excised and histologically found to be a follicular thyroid carcinoma metastasis.

Key words: Carcinoma, epidural, metastasis, thyroid.

Özet: Tiroidin papiller-folliküler karsinomu çoğunlukla tiroid beziyle sınırlıdır ve metastazları hemen daima akciğer, kemik veya karaciğerde görülür. Beyin metastazı nadirdir, kafaiçinde epidural metastaz bildirilmemiştir. Frontal yerleşimli epidural kitle lezyonu saptanarak çıkarılan bir hastamızda histopatolojik inceleme sonucu folliküler tiroid karsinomu olarak bildirilmiştir.

Anahtar sözcükler: Epidural, karsinoma, metastaz, tiroid

## INTRODUCTION

Treatment of metastatic brain tumors is still controversial. Thyroid carcinoma metastasis to the brain is rare and surgery alone is not successful. Aggressive surgery and radioactive iodine treatment should be performed. Recurrences are evaluated by serum thyroglobulin levels

### CASE REPORT

A 50 year-old female patient presented with complaints of progressive headache and tinnitus. Neurological examination was normal. On plain skull radiographs, erosion of the frontal bone was seen. Computerized tomography (CT) revealed a left-sided frontal epidural mass lesion 7x4x6 cm in size with significant contrast enhancement and frontal bone erosion (Figure 1). A left frontal craniotomy was performed. The tumor was well vascularized and the dura was involved. During the operation severe bleeding occurred and was controlled by circular

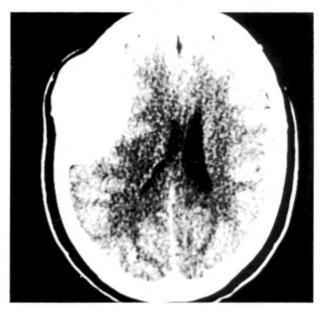

Figure 1: Preoperative CT scan shows a left frontal epidural mass lesion

dural incision. The tumor was totally excised. There was no sign of subdural invasion. Histopathological examination revealed follicular thyroid carcinoma metastasis (Figure 2). Serum T3, T4 and TSH levels were normal but thyroid sintigraphy showed active nodules, and serum thyroglobulin level was 191 mg/ mL (normal values: 0-75 mg/mL). Subtotal thyroidectomy was performed, and histopathological examination revealed follicular thyroid carcinoma (Figure 3). Radioactive iodine (100 mCi I131) was given. Postoperative thyroid sintigraphy showed minimal enhancement. Bone scintigraphy, chest xray, and abdominal ultrasonography showed no evidence of metastases. Throughout the postoperative nine month period, the patient had no neurological deficit and no sign of recurrence. Serum thyroglobulin level was still above normal value, 102 mg/mL.

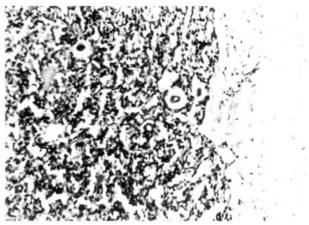

Figure 2: Histologic examination reveals the tumor and the intact dura. (H&E, X10)

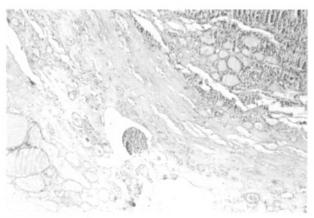

Figure 3: Microscopic appearance of the primary thyroid tumor. Area of the follicular carcinoma (right upper corner) with intravascular invasion and normal areas (left lower corner). (H&E, X100)

#### DISCUSSION

The incidence of thyroid carcinoma is estimated to be 1/25000 - 1/27000. Although metastasis to the lungs and bones occur commonly, brain metastasis is rare (9). Papillary-follicular thyroid carcinoma usually remains localized to the thyroid bed, and in cases of metastasis almost always involves the lungs, bones or liver. Parker et al. (8), and Venkatesh et al. (9) reported papillary-follicular thyroid carcinoma metastases to the brain parenchyma. Prevalence of brain metastasis in reported series of thyroid carcinoma is summarized in Table I.

Surgery, radioactive iodine treatment, and radiotherapy are the main therapies used in these patients (6,9). An aggressive surgical approach for isolated metastasis may be beneficial (9). We totally excised the intracranial tumor and two months later subtotal thyroidectomy was performed. Radioactive iodine treatment was also given.

Many thyroid carcinomas secrete thyroglobulin, and in the presence of metastasis high concentrations of this marker may be detectable in the serum. Thyroglobulin levels are used as a marker of recurrence during follow-up (1). In this patient, serum thyroglobulin level has increased two-fold at the beginning.

Table I. Prevalence of brain metastases in reported series of thyroid carcinoma

Source	Number of patients	Predominant Tumor Histology	Number of patients with local extension or metastasis to bone lung or liver	
Ibanez et al.	12	Papillary	5	1
(5)	4	Follicular	2	0
Harness et al.	260	Papillary	28	0
(4)	73	Follicular	8	0
Mazzafferi et al.(7)	576	Papillary	77	0
Figg et al. (2)	105	Papillary	23	0
	20	Follicular	2	0
Frauenhoffer	152	Papillary	27	0
et al (3)	39	Follicular	7	0
Young et al. (10)	214	Follicular	20	0
Edmonds (1)	128 Total	Papillary	4	1
		Follicular	4	0
Venkatesh (9)	571 Total	Papillary	?	8
		Follicular		1
		Hurthle-cel	1	2
TOTAL	2154		207	13

Prognosis of thyroid carcinomas is poor in the presence of brain metastasis. Venkatesh et al. reported survival to be between 3-75 months (mean 8 months) from time of diagnosis in eleven cases (9). There was no sign of recurrence in our patient in the postoperative ninth month.

Metastasis of thyroid carcinoma to the brain is rare. Aggressive surgery, and radioactive iodine treatment should be performed. After treatment, serum thyroglobulin level should be checked periodically. Prognosis is poor.

Correspondence: Metin Güner, MD

Dokuz Eylül University School of Medicine Department of Neurosurgery 35340 İnciraltı, İzmir, Turkey Telephone: (232) 259 59 59 / 3300

#### REFERENCES

- Edmonds CJ, Willis CL: Serum thyroglobulin in the investigation of patients presenting with metastases. Br J Radiol 61:317-9,1988
- 2. Figg DM, Bratt HJ, VanVliet PD, Dean RE: Thyroid

- cancer: diagnosis and management based on a review of 142 cases. Am J Surg 135: 671-674,1978
- Frauenhoffer CM, Patchefsky AS, Çobanoğlu A: Thyroid carcinoma: a clinical and pathologic study of 125 cases. Cancer 43: 2414-2421,1979
- Harness JK, Thompson NW, Sisson JC, Beierwaltes WH: Proceedings: Differentiated thyroid carcinomas. Treatment of distant metastases. Arch Surg 108: 410-419,1974
- Ibanez ML, Russell WO, Albores SJ, Lampertico-P, White EC, Clark RL: Thyroid carcinoma-biologic behavior and mortality. Postmortem findings in 42 cases, including 27 in which the disease was fatal. Cancer 19:1039-1052,1966
- Maheshwari YK, Hill CS, Haynie TP, Hickey RC, Samaan NA: <sup>131</sup>I therapy in differentiated thyroid carcinoma. Cancer 47:664-671,1981
- 7. Mazzaferri EL, Young RL: Papillary thyroid carcinoma: a 10 year follow-up report of the impact of therapy in 576 patients. Am J Med 70: 511-518,1981
- Parker LN, Wu SY, Kim DD, Kollin J, Prasasvinichai S: Recurrence of papillary thyroid carcinoma as a focal neurologic deficit. Arch Intern Med 146:1985-7,1986
- Venkatesh S, Leavens ME, Samaan NA: Brain metastases in patients with well differentiated thyroid carcinoma: study of 11 cases. Eur J Surg Oncol 16:448-450,1990
- Young RL, Mazzaferri EL, Rahe AJ, Dorfman SG: Pure follicular thyroid carcinoma: impact of therapy in 214 patients. J Nucl Med 21: 733-737,1980

11th Scientific Convention
Turkish Neurosurgical Society
May 16-20, 1997
Dedeman Hotel, Antalya, Turkey