



DOI: 10.5137/1019-5149.JTN.30444-20.2



Received: 24.04.2020 Accepted: 29.06.2020

Published Online: 26.03.2021

# Comparison of TachoComb and TissuDura in Terms of Adverse Effects and Complications in Duraplasty in Rats

Ahmet KARKUCAK<sup>1</sup>, Dursun TURKOZ<sup>1</sup>, Birol BAYRAKTAR<sup>1</sup>, Aytac TURKOZ<sup>2</sup>, Cengiz COKLUK<sup>3</sup>

<sup>1</sup>University of Health Sciences, Samsun Education and Research Hospital, Department of Neurosurgery. Samsun, Turkey <sup>2</sup>Medibafra Hospital, Department of Neurosurgery, Samsun, Turkey <sup>3</sup>Ondokuz Mayis University, Faculty of Medicine, Department of Neurosurgery, Samsun, Turkey

Corresponding author: Dursun TURKOZ 📧 turkozdursun@gmail.com

# ABSTRACT

**AIM:** To compare two synthetic graft materials, TachoComb<sup>®</sup>, a fibrin sealant composed of collagen, fibrinogen, thrombin and aprotinin and TissuDura<sup>®</sup>, a collagen-based biomatrix.

**MATERIAL and METHODS:** Thirty Sprague–Dawley rats were randomly divided into three groups with 10 animals in each group. A dural defect was created on the left parietal bone of each animal, and the dural defect was repaired using either TachoComb<sup>®</sup> (TachoComb group) or TissuDura<sup>®</sup> (TissuDura group). Sham animals did not receive any dural graft. After 21 days of follow-up, the brain was dissected, and inflammation, oedema, gliosis and foreign body reaction in the bone and parenchymal tissue were investigated histopathologically.

**RESULTS:** The TachoComb group showed significantly greater inflammation, gliosis and parenchymal foreign body reaction compared with the sham group. By contrast, the TissuDura group had significantly lower gliosis and insignificantly less inflammation in the bone and parenchymal foreign body reaction compared with the TachoComb group.

**CONCLUSION:** In conclusion, our results suggest that TissuDura<sup>®</sup> may be considered more biocompatible than TachoComb® in duraplasty.

KEYWORDS: Dura mater, Gliosis, Inflammation, Rats

# INTRODUCTION

The dura mater is the thickest and outermost layer of the meninges of the brain and surrounds and protects the brain and spinal cord. It comprises fibroblasts and large amounts of extracellular collagen (18). Besides the function of the cranial dura to support the brain mechanically, its functional roles include the control of venous blood outflow from the brain (11,61), regulation of neurogenesis and axonal behaviour (56). In the literature, causes of dural defects include trauma (58), and neurosurgical interventions (21), leading to dural tears, tumour infiltration (27), dural arteriovenous fistulas (13,46,57), and empty sella syndrome (40).

Duraplasty is the procedure to repair dural defects by using graft materials from various sources when the primary sutures may be problematic (41). An ideal dural graft should mimic the features of the host dura as much as possible: it should be flexible, relatively inert, elastic in nature and tensile; it should be able to close the subarachnoid space in a watertight manner and be resistant to infections and inexpensive (32,36,59). Autologous tissue (43,63), and various synthetic dural grafts (28,51) may be used while performing duraplasty. Nonautologous dural substitutes are preferred because they are easily acquired; however, disadvantages include haemorrhage (45), cerebrospinal fluid (CSF) leaks (1), eosinophilic aseptic meningitis (4), and extended wound healing period (54). By contrast, despite the benefits of

 Ahmet KARKUCAK
 (b): 0000-0003-2522-1822

 Dursun TURKOZ
 (b): 0000-0003-3599-0895

 Birol BAYRAKTAR
 (b): 0000-0003-4546-2797

Aytac TURKOZ (0): 0000-0002-6520-2602 Cengiz COKLUK (0): 0000-0003-2146-3621 autologous grafts, such as they do not arise immune and/ or immuno-allergic response, are cheap and very effective in blocking CSF leaks (1,6,20,25), they may lead to increased mortality rates and cause elevated risks of wound breakdown, infection, local pain syndrome and aesthetic problems due to extended wound healing period (1). The goal of achieving a watertight closure to reduce the risks of duraplasty led to a search for new materials for this procedure (60). Synthetic dural grafts are another option for duraplasty, and advantages of synthetic dural grafts include uniformity and availability, and they can be cut to the required shape for duraplasty (51). Various synthetic materials, including polyglycolic acid and polylactic-co-glycolic acid (44), and natural compounds, such as gelatin (22) and collagen (37), have been implicated in duraplasty.

TissuDura (TissuDura®; Baxter, Vienna, Austria) is a natural collagen biomatrix derived from equine Achilles tendon (42). Its biocompatibility with low incidence of inflammation and adhesions, as well as its nontoxic profile make it a valuable candidate for duraplasty (7,16,53). By contrast, TachoComb (TachoComb®; Nycomed, Ismanig, Germany) is a widely used fibrin sealant for tissue adhesion and closure during various surgeries and composed of a collagen patch coated with a combination of human fibrinogen and bovine thrombin and aprotinin (23). The mechanism for successful duraplasty with graft material includes generation of watertight, elastic and durable living tissue barrier with the combination of thrombin, fibrinogen, coagulation factors and fibrinolysis inhibitor aprotinin and with the support of the collagen matrix (2,35,49). TachoComb was known to be advantageous due to its rapid and practical application with coagulation uniformity on the bleeding regions (34).

Our study aimed to compare the efficacy and biocompatibility of the two synthetic collagen-based dural grafts, the TachoComb and TissuDura, in experiment models of dural defect in rats.

# MATERIAL and METHODS

#### Animal Husbandry and Experimental Setup

The present study was approved by local ethics committee (Approval number: 2009/27, date: 27/04/2009) on animal experiments and conducted in experimental animal laboratory in our institution. Thirty Sprague–Dawley rats aged between 16 and 20 weeks weighing 300–400 g in both sexes were equally and randomly divided into three groups: the TachoComb, TissuDura and sham groups. The animals were kept under controlled temperatures ( $21^{\circ}C \pm 1^{\circ}C$ ) and lighting conditions (12-h light/dark cycle) in individual cages. Standard rat chow and tap water were provided *ad libitum*. The animals were starved of food for 12 hours with free access to water preoperatively.

For surgery, the animals were anesthetised by intraperitoneal administration of 10 mg/kg xylazine (Rompun<sup>®</sup>, Bayer) and 80 mg/kg ketamine hydrochloride (Ketalar<sup>®</sup>, Parke Davis). After anaesthesia was administered, the surgical site was shaved, and the skin was cleaned with 10% povidone iodine solution.

Subsequently, 2-cm incisions were carefully performed, and the subcutaneous layers were dissected. A burr hole was carefully created on the parietal bone by using a high-speed dental drill with 3-mm ball-end, and the dura mater was exposed. A 3-mm dural defect was constituted in the dura by using a sterile no. 11 scalpel blade. Either TachoComb<sup>®</sup> or TissuDura<sup>®</sup> with a size of 0.5 cm × 0.5 cm was placed on the dural defects in the TachoComb and TissuDura groups, respectively. By contrast, the sham group did not receive any graft placement. The skin and subcutaneous tissue were sutured with 4–0 silk sutures following homeostasis. The incisions were cleaned with 10% povidone iodine solution, and the animals were placed in their prewarmed cages.

The cages were kept under stable temperature to maintain the body temperature of the rats. The animals were administered with 2 mg/kg paracetamol for 3 days *per os*. The rats were postoperatively followed in terms of general behaviour, neurological findings, mobility and infection for 21 days. Development of abnormal posture and motor deficits, rubor at the incision site, signs of infection, such as pus formation and oozing on the incision site and reduced food and water intake, were determined as exclusion criteria.

On postoperative day 21, the rats were decapitated under general anaesthesia, and both cerebral hemispheres and dura mater were removed *en bloc* for histopathological evaluations.

#### **Histopathological Evaluations**

The cerebral parenchyma and dura mater were fixed with 10% formalin. Transverse samples containing the lesion area from the cerebral tissue and dura mater were embedded in paraffin blocks. The parietal bone samples were decalcified in acid for 5 days and embedded in paraffin blocks. Slices with 5-µm thickness were taken from the paraffin-embedded samples and stained with haematoxylin and eosin (H&E) and luxol fast blue stains by using standard histological protocols. All histopathologic evaluations were performed under a light microscope by an experienced pathologist who was blinded to the groups. Each slice was evaluated for oedema, gliosis, inflammatory cell accumulation, foreign body reaction and gliosis (Table I).

#### **Statistical Analysis**

Scoring data were presented as mean  $\pm$  standard deviation (SD). Statistical analyses were performed using GraphPad Prism 7 (GraphPad Software, USA). Normal data distribution was compared using Shapiro–Wilk normality test. Data were compared using the Kruskal–Wallis test followed by Dunn multiple comparison test. Statistical significance was accepted for p<0.05.

# RESULTS

All rats completed the follow-up period of 21 days.

### Inflammation

The parenchyma was inflamed in one, seven and three animals in the sham, TachoComb and TissuDura groups, respectively. The parenchymal inflammation scores of the

Score	Inflammation	Foreign body reaction	Edema	Gliosis
0	None	None	None	None
1	Mild	Limited	Mild	Mild
2	Moderate	Widespread	Moderate	Moderate
3	Severe	Widespread and necrosis	Severe	Severe

Table I: Histopathological Scoring Scale for Inflammation, Foreign Body Reaction, Edema and Gliosis

 Table II: Histopathological Scoring in Sham, TachoComb and TissuDura Groups of Animals. (Data are represented as mean ± SD; n=10 animals in each groups)

	Inflammation		Edema	Gliosis	Foreign body reaction	
	Parenchyma	Bone			Parenchyma	Bone
Sham	0.1 ± 0.31 <sup>b</sup>	$0 \pm 0^{a}$	$0.2 \pm 0.42$	$0.1 \pm 0.31^{a}$	$0 \pm 0^{b, d}$	0 ± 0
TachoComb	1.3 ± 1.16 <sup>⊳</sup>	$0.5 \pm 0.52^{a}$	0.6 ± 0.51	$0.9 \pm 0.73^{a,  x}$	$2 \pm 0^{d}$	$0.6 \pm 0.69$
TissuDura	0.3 ± 0.48	0.2 ± 0.42	0.2 ± 0.42	$0.2 \pm 0.42^{\times}$	1.2 ± 0.42 <sup>b</sup>	0.5 ± 0.84

<sup>a and x</sup> p<0.05, <sup>b</sup>p<0.01, <sup>d</sup>p<0.0001.

animals in the TachoComb group was significantly higher than those of the animals in the sham group (p=0.0091; Figure 1A and C), whereas no significant difference was found between the sham and TissuDura groups (p>0.05; Table II). Moreover, parenchymal inflammation in the TissuDura group was lower than that in the TachoComb group animals, but was not significant (p=0.0846; Figure 1B and C).

With regard to the inflammation in the bone, none of the animals in the sham group showed inflammation. By contrast, five and two animals in the TachoComb and TissuDura groups, respectively, showed inflammation in the bone. In the TachoComb group, the mean score of inflammation in the bone was significantly higher than sham group (p=0.0281; Table II). By contrast, no significant differences were found in the inflammation scores in the bone between the TissuDura and sham groups (p>0.05).

#### Oedema

Oedema was observed in two, six and two animals in the sham, TachoComb and TissuDura groups, respectively. No significant differences were found in the oedema severity between any of the groups (p>0.05; Table II).

#### Gliosis

The parenchymal gliosis at the vicinity of the primary surgical area or gliosis secondary to the foreign body reaction was evaluated, and moderate and mild gliosis was observed in two and five animals in the TachoComb group. By contrast, mild gliosis was observed in two animals and one animal of the TissuDura and sham groups, respectively. The oedema scores of the TachoComb group of animals were significantly higher than those of both sham and TissuDura groups (p<0.05; Figure 1A-C), whereas no significant differences were found between the sham and TissuDura groups (p>0.05; Table II).

#### Parenchymal foreign body reaction

Widespread foreign body reaction was observed in all and in two animals in the TachoComb and TissuDura groups, respectively, whereas limited parenchymal foreign body reaction was observed in eight animals in the TissuDura group. The sham group of animals did not exhibit any parenchymal foreign body reaction. The parenchymal foreign body reaction scores were significantly higher in TachoComb and TissuDura groups compared with the sham group (p<0.0001 and p<0.01, respectively), whereas no significant differences were observed between the TachoComb and TissuDura groups (p=0.0912).

#### **Bone Foreign Body Reaction**

In the TachoComb group, five animals and one animal had limited and widespread foreign body reaction, respectively. By contrast, seven animals in the TissuDura group had no reaction in the bone tissue, whereas two animals and one animal had widespread and limited foreign body reaction, respectively (Figure 1A and D). The sham group had no foreign body reaction in the bone tissues. No significant differences between the groups were observed in the score of foreign body reaction in the bone (p>0.05; Table II).

# DISCUSSION

The dura mater is the outermost and thickest meninx surrounding the brain and spinal cord and forms a protective barrier (53). It also isolates the CSF from the outside medium, protecting the nervous system from infections (14,36). The integrity of the dura mater is disrupted not only due to several reasons, including neoplastic infiltrations (27), and trauma (58), but also during neurosurgical interventions (21). To prevent complications that may occur due to dura mater damage (8,9,19,26,48), watertight repair of the dura should always be performed during the management (7,12,29).

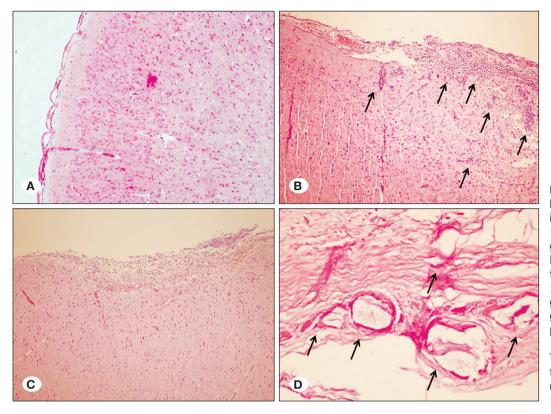

Figure 1: Representative histopathological findings in A) the sham (H&E ×200) and B) TissuDura groups. The black arrows indicate inflammation in the region of interest (H&E ×200), C) TachoComb group. Widespread gliosis is observed in the parenchymal tissue (H&E ×200). D) TissuDura group. The black arrows indicate the inflammation in the region of interest (H&E ×400).

Various methods have been performed to repair dural defects. The best method to treat dural tears is primary watertight dural repair (62). In such cases, the nutrition of the autologous tissue is not disturbed, and the tissue is repaired as close as possible to its natural status (31). In cases where the use of this method is feasible, alternative dural graft materials, including autologous, nonautologous and synthetic grafts are used (3,14,36). The advantages of the synthetic dura grafts include their availability (51) with various alternatives (22,37,44,51), their biomechanical properties (24), flexibility (38), and being a self-adhesive (50). Furthermore, other advantages include easiness of application (28), shorter operating room times (5), and reduction in inflammatory or allergic reactions (28).

In recent years, two materials among synthetic grafts, the TachoComb<sup>®</sup> (Nycomend, Ismany, Germany) (2,23,34) and TissuDura<sup>®</sup> (Baxter, Deutschland, Germany) (7,16,53) became popular in duraplasty. This paper compared the suitability and adverse effects of TachoComb<sup>®</sup> and TissuDura<sup>®</sup> as dural substitutes.

Neuroinflammation is characterised by several factors, including gliotic activity, leucocyte infiltration to the damaged area and increased inflammatory factor levels (52). In our study, we observed significant induced inflammation in the bone and parenchymal tissue in the TachoComb group compared with the sham group. A previous study by Ozel et al. on rats that underwent colon anastomosis, higher perianastomotic inflammation in the surgical area was observed compared with the sutures, suggesting that increased inflammation may

increase the duration of the healing process (39). By contrast, no differences were found between the TissuDura and sham groups in terms of inflammation. Although no significant differences between the TachoComb and TissuDura groups were observed with regard to inflammation, the TissuDura tended to cause lower parenchymal inflammation in the surgical area, suggesting that the healing process might be faster in the TissuDura group. Moreover, inflammatory activity upon duraplasty with synthetic materials has been reported by several studies (10,15,17,30). By contrast, gliosis was elevated by TachoComb duraplasty, whereas a significantly lower gliosis was observed in the TissuDura group compared with the TachoComb group.

Foreign body reaction may be observed after duraplasty (33,47,55). In our study, we observed that TachoComb and TissuDura groups showed significantly higher parenchymal foreign body reaction than the sham group. Moreover, the reaction in the TissuDura group was lower than that in the TachoComb group, and the difference was not significant. Additionally, no significant differences were found between three groups in terms of oedema and the foreign body reaction in bone.

# CONCLUSION

The material of the dural substitute possesses a great importance in duraplasty. In conclusion, our results suggest that TissuDura<sup>®</sup> possesses more biocompatibility than TachoComb<sup>®</sup>.

# ACKNOWLEDGEMENTS

This study did not receive any grants, and corporate support and was conducted with the efforts of all authors.

The authors would like to thank Mehmet Kefeli, M.D. for his valuable efforts in evaluating histopathological specimens.

# REFERENCES

- Abla AA, Link T, Fusco D, Wilson DA, Sonntag VKH: Comparison of dural grafts in Chiari decompression surgery: Review of the literature. J Craniovertebr Junction Spine 1:29-37, 2010
- Agus GB, Bono AV, Mira E, Olivero S, Peilowich A, Homdrum E, Benelli C: Hemostatic efficacy and safety of TachoComb in surgery. Ready to use and rapid hemostatic agent. International Surgery 81:316-319, 1996
- Alleyene CH Jr, Cawley CM, Barrow DL, Poff BC, Powell MD, Sawhney AS, Dillehay DL: Efficacy and biocompatibility of a photopolymerized, synthetic, absorbable hydrogel as a dural sealant in a canine craniotomy model. J Neurosurg 88:308-313, 1998
- Alleyne CH Jr, Barrow DL: Immune response in hosts with cadaveric dural grafts. Report of two cases. J Neurosurg 81:610-613, 1994
- Azzam D, Romiyo P, Nguyen T, Sheppard JP, Alkhalid Y, Lagman C, Prashant GN, Yang I: Dural repair in cranial surgery is associated with moderate rates of complications with both autologous and nonautologous dural substitutes. World Neurosurgery 113:244-248, 2018
- Barrientos S, Leif M, Hon HH, Aizenberg M, Wong S: Duraplasty using autologous fascia lata and latissimus dorsi free flap for chronic cerebrospinal fluid leak. J Craniofac Surg 30(7):e671-e674, 2019
- Biroli F, Esposito F, Fusco M, Bani GG, Signorelli A, de Divitiis O, Cappabianca P, Cavallo LM: Novel equine collagen-only dural substitute. Neurosurgery 62:273-274; discussion 274, 2008
- Bosacco SJ, Gardner MJ, Guille JT: Evaluation and treatment of dural tears in lumbar spine surgery: A review. Clin Orthop Relat Res 389:238-247, 2001
- Cammisa FP Jr, Girardi FP, Sangani PK, Parvataneni HK, Cadag S, Sandhu HS: Incidental durotomy in spine surgery. Spine 25:2663-2667, 2000
- Cohen AR, Aleksic S, Ransohoff J: Inflammatory reaction to synthetic dural substitute. Case report. J Neurosurg 70:633-635, 1989
- Davidson JR, Mack J, Gutnikova A, Varatharaj A, Darby S, Squier W: Developmental changes in human dural innervation. Childs Nerv Syst 28:665-671, 2012
- Depreitere B, van Loon J, Goffin J: Management of acute intraoperative cerebrospinal fluid leaks. ArgoSpine News & Journal 24:178-182, 2012
- Erdogan C, Hakyemez B, Arat A, Kocaeli H, Bekar A, Parlak M: Spinal dural arteriovenous fistula in a case with lipomyelodysplasia. Br J Radiol 80:e98-e100, 2007
- 14. Esposito F, Cappabianca P, Fusco M, Cavallo LM, Bani GG, Biroli F, Sparano A, de Divitiis O, Signorelli A: Collagen-only biomatrix as a novel dural substitute. Examination of the efficacy, safety and outcome: Clinical experience on a series of 208 patients. Clin Neurol Neurosurg 110:343-351, 2008

- 15. Fisher WS III, Six EG: Cervical myelopathy from dural substitute. Neurosurgery 13:715-717, 1983
- Gazzeri R, Neroni M, Alfieri A, Galarza M, Faiola A, Esposito S, Giordano M: Transparent equine collagen biomatrix as dural repair. A prospective clinical study. Acta Neurochirurgica 151:537-543, 2009
- Gomez H, Little JR: Spinal cord compression: A complication of silicone-coated dacron dural grafts. Report of two cases. Neurosurgery 24:115-118, 1989
- 18. Haines DE: On the question of a subdural space. Anat Rec 230:3-21, 1991
- Hodges SD, Humphreys SC, Eck JC, Covington LA: Management of incidental durotomy without mandatory bed rest. A retrospective review of 20 cases. Spine 24:2062-2064, 1999
- 20. Hoffman CE, Souweidane MM: Cerebrospinal fluid-related complications with autologous duraplasty and arachnoid sparing in type I Chiari malformation. Neurosurgery 62:156-160; discussion 160-161, 2008
- Kalevski SK, Peev NA, Haritonov DG: Incidental dural tears in lumbar decompressive surgery: Incidence, causes, treatment, results. Asian J Neurosurg 5:54-59, 2010
- 22. Kawai H, Nakagawa I, Nishimura F, Motoyama Y, Park Y-S, Nakamura M, Nakase H, Suzuki S, Ikada Y: Effectiveness of a new gelatin sealant system for dural closure. Neurol Res 36:866-872, 2014
- 23. Kawasaki S, Origasa H, Tetens V, Kobayashi M: Comparison of TachoSil and TachoComb in patients undergoing liver resection-a randomized, double-blind, non-inferiority trial. Langenbecks Arch Surg 402:591-598, 2017
- 24. Kizmazoglu C, Aydin HE, Kaya I, Atar M, Husemoglu B, Kalemci O, Sozer G, Havitcioglu H: Comparison of biomechanical properties of dura mater substitutes and cranial human dura mater: An in vitro study. J Korean Neurosurg Soc 62:635-642, 2019
- 25. Lam FC, Kasper E: Augmented autologous pericranium duraplasty in 100 posterior fossa surgeries-a retrospective case series. Neurosurgery 71:ons302-307, 2012
- 26. Le AX, Rogers DE, Dawson EG, Kropf MA, De Grange DA, Delamarter RB: Unrecognized durotomy after lumbar discectomy: A report of four cases associated with the use of ADCON-L. Spine 26:115-117; discussion 118, 2001
- 27. Lyndon D, Lansley JA, Evanson J, Krishnan AS: Dural masses: Meningiomas and their mimics. Insights Imaging 10(1):11, 2019
- MacEwan MR, Kovacs T, Osbun J, Ray WZ: Comparative analysis of a fully-synthetic nanofabricated dura substitute and bovine collagen dura substitute in a large animal model of dural repair. Interdisciplinary Neurosurgery 13:145-150, 2018
- 29. Malliti M, Page P, Gury C, Chomette E, Nataf F, Roux FX: Comparison of deep wound infection rates using a synthetic dural substitute (neuro-patch) or pericranium graft for dural closure: A clinical review of 1 year. Neurosurgery 54:599-603; discussion 603-604, 2004
- Mark CP, Patrick KC, William DB, Robert FS: Application of a hydrogel sealant improves watertight closures of duraplasty onlay grafts in a canine craniotomy model. J Neurosurg 107:642-650, 2007
- Martínez-Lage JF, Pérez-Espejo MA, Palazón JH, López Hernández F, Puerta P: Autologous tissues for dural grafting in children: A report of 56 cases. Childs Nerv Syst 22:139-144, 2006

- Matsumoto K, Nakamura T, Fukuda S, Sekine T, Ueda H, Shimizu Y: A gelatin coated collagen-polyglycolic acid composite membrane as a dural substitute. ASAIO J 47:641-645, 2001
- Nakagawa S, Hayashi T, Anegawa S, Nakashima S, Shimokawa S, Furukawa Y: Postoperative infection after duraplasty with expanded polytetrafluoroethylene sheet. Neurologia Medico-Chirurgica 43:120-124; discussion 124, 2003
- Nakajima K, Yasumasa K, Endo S, Takahashi T, Kai Y, Nezu R, Nishida T: A simple application technique of fibrin-coated collagen fleece (TachoComb) in laparoscopic surgery. Surgery Today 37:176-179, 2007
- Narotam PK, José S, Nathoo N, Taylon C, Vora Y: Collagen matrix (DuraGen) in dural repair: Analysis of a new modified technique. Spine 29:2861-2867; discussion 2868-2869, 2004
- Narotam PK, Qiao F, Nathoo N: Collagen matrix duraplasty for posterior fossa surgery: Evaluation of surgical technique in 52 adult patients. Clinical article. J Neurosurg 111:380-386, 2009
- Narotam PK, van Dellen JR, Bhoola KD: A clinicopathological study of collagen sponge as a dural graft in neurosurgery. J Neurosurg 82:406-412, 1995
- Neulen A, Gutenberg A, Takács I, Wéber G, Wegmann J, Schulz-Schaeffer W, Giese A: Evaluation of efficacy and biocompatibility of a novel semisynthetic collagen matrix as a dural onlay graft in a large animal model. Acta Neurochirurgica 153:2241-2250, 2011
- Ozel SK, Kazez A, Akpolat N: Does a fibrin-collagen patch support early anastomotic healing in the colon? An experimental study. Techniques in Coloproctology 10:233-236, 2006
- 40. Paik KK, Lim SK, Lee HC, Lee EJ, Huh KB, Kim DI, Suh JH: Empty sella syndrome associated with central nervous system cysticercosis. Korean J Intern Med 3:128-131, 1988
- 41. Palm SJ, Kirsch WM, Zhu YH, Peckham N, Kihara S, Anton R, Anton T, Balzer K, Eickmann T: Dural closure with nonpenetrating clips prevents meningoneural adhesions: An experimental study in dogs. Neurosurgery 45:875-882, 1999
- 42. Parlato C, di Nuzzo G, Luongo M, Parlato RS, Accardo M, Cuccurullo L, Moraci A: Use of a collagen biomatrix (TissuDura) for dura repair: A long-term neuroradiological and neuropathological evaluation. Acta Neurochirurgica 153:142-147, 2011
- Perrini P: Technical nuances of autologous pericranium harvesting for dural closure in Chiari malformation surgery. J Neurol Surg B Skull Base 76:90-93, 2015
- Potter W, Kalil RE, Kao WJ: Biomimetic material systems for neural progenitor cell-based therapy. Front Biosci 13:806-821, 2008
- 45. Robertson SC, Menezes AH: Hemorrhagic complications in association with silastic dural substitute: Pediatric and adult case reports with a review of the literature. Neurosurgery 40:201-206, 1997
- 46. Rosenblum B, Oldfield EH, Doppman JL, Di Chiro G: Spinal arteriovenous malformations: A comparison of dural arteriovenous fistulas and intradural AVM's in 81 patients. J Neurosurg 67:795-802, 1987
- 47. Safdar A, Kohn LF, Narayan KK: Acute foreign body reaction to synthetic dural graft. Am J Med 113:529, 2002

- Saxler G, Krämer J, Barden B, Kurt A, Pförtner J, Bernsmann K: The long-term clinical sequelae of incidental durotomy in lumbar disc surgery. Spine 30:2298-2302, 2005
- Schelling G, Block T, Gokel M, Blanke E, Hammer C, Brendel W: Application of a fibrinogen-thrombin-collagen-based hemostyptic agent in experimental injuries of liver and spleen. Journal of Trauma 28:472-475, 1988
- 50. Schiariti M, Acerbi F, Broggi M, Tringali G, Raggi A, Broggi G, Ferroli P: Two alternative dural sealing techniques in posterior fossa surgery: (Polylactide-co-glycolide) self-adhesive resorbable membrane versus polyethylene glycol hydrogel. Surg Neurol Int 5:171-171, 2014
- Schmalz P, Griessenauer C, Ogilvy CS, Thomas AJ: Use of an absorbable synthetic polymer dural substitute for repair of dural defects: A technical note. Cureus 10:e2127-e2127, 2018
- 52. Song Y, Li S, Song B, Zhang Y, Gao W, Li N, Fan K, Ma J: The pathological changes in the spinal cord after dural tear with and without autologous fascia repair. European Spine Journal 23:1531-1540, 2014
- 53. Stendel R, Danne M, Fiss I, Klein I, Schilling A, Hammersen S, Pietilae T, Jänisch W, Hopfenmüller W: Efficacy and safety of a collagen matrix for cranial and spinal dural reconstruction using different fixation techniques. J Neurosurg 109:215-221, 2008
- 54. Stevens EA, Powers AK, Sweasey TA, Tatter SB, Ojemann RG: Simplified harvest of autologous pericranium for duraplasty in Chiari malformation Type I. Technical note. J Neurosurg Spine 11:80-83, 2009
- 55. Sun H, Wang H, Diao Y, Tu Y, Li X, Zhao W, Ren J, Zhang S: Large retrospective study of artificial dura substitute in patients with traumatic brain injury undergo decompressive craniectomy. Brain and Behavior 8:e00907, 2018
- Suter TACS, DeLoughery ZJ, Jaworski A: Meninges-derived cues control axon guidance. Dev Biol 430:1-10, 2017
- 57. Talenti G, Vitale G, Cester G, Della Puppa A, Faggin R, Causin F: Rare association between spinal dural arteriovenous fistulas and dysraphisms: Report of two cases and review of the literature with a focus on pitfalls in diagnosis and treatment. Interv Neuroradiol 23:458-464, 2017
- 58. Tekkök IH: Spontaneous spinal cord herniation: Case report and review of the literature. Neurosurgery 46:485-492, 2000
- 59. Vanaclocha V, Saiz-Sapena N: Duraplasty with freeze-dried cadaveric dura versus occipital pericranium for Chiari type I malformation: Comparative study. Acta Neurochirurgica 139:112-119, 1997
- Warren WL, Medary MB, Dureza CD, Bellotte JB, Flannagan PP, Oh MY, Fukushima T: Dural repair using acellular human dermis: Experience with 200 cases: Technique assessment. Neurosurgery 46:1391-1396, 2000
- 61. Weller RO, Sharp MM, Christodoulides M, Carare RO, Møllgård K: The meninges as barriers and facilitators for the movement of fluid, cells and pathogens related to the rodent and human CNS. Acta Neuropathol 135:363-385, 2018
- 62. Wolff S, Kheirredine W, Riouallon G: Surgical dural tears: Prevalence and updated management protocol based on 1359 lumbar vertebra interventions. Orthop Traumatol Surg Res 98:879-886, 2012
- Zhang L, Yi Z, Duan H, Li L: A novel autologous duraplasty in situ technique for the treatment of Chiari malformation Type I. J Neurosurg 126:91-97, 2017