



Lumbar Segmental Instability and Deformity

Lomber Segmental İnstabilite ve Deformite

Tuncer SUZER

American Hospital, Department of Neurosurgery, Istanbul, Turkey

Corresponding Author: Tuncer SUZER / E-mail: tuncers@amerikanhastanesi.org

ABSTRACT

Lumbar spine instability develops as a result of a gradual degenerative process. Segmental instability causes chronic low back pain and decreases the quality of life of the patient. The deformity that develops secondary to lumbar instability is seen as coronal and sagittal imbalance. The diagnosis is made with the radiological and clinical findings. Surgery and stabilization is necessary for those patients when conservative treatment modalities fail.

KEYWORDS: Deformity, Segmental instability, Instrumentation

ÖΖ

Dejenerasyon başlayan omurgada zaman içerisinde stabilite bozulmakta ve instabilite gelişmektedir. Omurga segmentindeki değişikliklere bağlı olarak ortaya çıkan segmental instabilite kronik bel ağrısına yol açarak hastanın yaşam kalitesini bozmaktadır. İnstabilite sonrasında ortaya çıkan deformite hem sagital hem koronal planda balans bozukluğu ile karşımıza çıkmaktadır. İnstabilite ve deformite tanısı için radyolojik incelemeler ve klinik bulgular önemlidir. Konservatif tedaviden fayda görmeyen hastalara stabilizasyon uygulanmaktadır.

ANAHTAR SÖZCÜKLER: Deformite, Segmental instabilite, Enstrümantasyon

LUMBAR SEGMENTAL INSTABILITY

Lumbar segmental instability is a disorder occupying an important place in the patient group with chronic back pain. We encounter this entity less than we expect in our spine surgery practice because of the fact that it cannot be described in detail and viewed adequately. The reason may be due to the absence of any gold standard in the diagnosis and treatment methods of this disease.

Anatomic and biomechanical characteristics of the normal segment

To sufficiently understand the issue, anatomic, physiological and biomechanical characteristics of the structure that stabilize the spine and the lumbar spine segment must be known.

A Functional Spinal Unit (FSU) is the smallest physiological motion unit reflecting biomechanical characteristics in the entire spine. FSU (motion segment) consists of two adjacent vertebra, intervertebral disc and ligaments. This segment supports physiological and excessive loads overlapping on top of it, and also enables flexion, extension, lateral bending and neutral rotation in the sagittal, coronal and axial planes. Motion of the spine in every direction has a certain limit and level and they are defined as Range of Motion (ROM). Motion within physiological limits and conservation of ROM (range of motion) are very important for a stable spine. The motion that occurs within the spine with active movement of the muscles is limited by facets, disc, frontal and posterior ligament structures and stability is preserved by preventing excessive motion (1).

Compression at the front of the disc and an opening in facet joints develop during flexion motion at the sagittal plane. Any excessive motion that may occur is prevented especially by the posterior ligaments (interspinous and supraspinous), facet joint and capsule, intervertebral disc and paraspinal muscles (2, 3). Excessive motion during extension is prevented by anterior longitudinal ligament, the frontal side of the annulus fibrosis, facet joint and the rectus abdominus muscle (4, 5). Similarly, rotational motion above physiological limits is restricted by disc and facet joints.

Systems stabilizing the spine

Three subsystems that keep the spine stable against excessive loads are defined by Panjabi (6, 7).

- 1. Active subsystem: muscles, tendons
- 2. Passive subsystem (osteoligamentous): vertebra, facet, disc
- 3. Neural subsystem

As a result of the harmonious working of these 3 subsystems, sufficient stability may be obtained during posture change and static or dynamic overloads (Figure 1).

Active system: Muscle and tendon structures surrounding the vertebral colon are very important for stabilization and stability cannot be achieved even during lower loads in

case of absence or weakness. The active subsystem enables stabilization voluntarily or as a reflex when a load is applied on to spine (8). Sufficient support cannot be provided for the passive system and the required stability to protect the physiological motion during sudden overload can not develop in case of muscle dysfunction. Various studies regarding the problems occurring in spine stabilization in anatomic or functional disorders and insufficiencies of the active system are present in the literature (1, 7, 9, 10).

Passive system: This system consists of intervertebral disc, corpus vertebra, facet joints and ligament structures. The passive subsystem prevents the development of instabilities

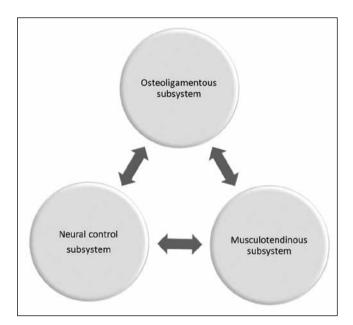

Figure 1: The active subsystem (muscles and tendons), *passive subsystem*, (intervertebral disc, facet joints, corpus vertebra and ligaments) and *neural subsystem* work together and prevent the risk of spinal instability.

by limiting the excessive motion that can appear during overload. When various problems such as stretch or relaxation of ligaments, nucleus pulposus degeneration and loss of flexibility, annular ruptures and weakening of annulus fibrosis and outer portion of the disc, or deterioration of anatomic structure of facet joint develop the passive subsystem may not perform its stabilizer function.

Neural control system: This is a subsystem that determines the current situation through a stimulus it receives from muscle, tendon and that which are the active and passive systems and provides spinal colon stabilization by means of the active system (spinal muscles).

More load than the body weight falls on the spine in normal stand up position and also when load is carried or sudden movements are made. These 3 sub-systems should work in cooperation to carry this load and to prevent any injury to the spine. Contraction of the muscles, performance of necessary physiological movements, prevention of excessive motions with ligaments and muscles and performance of all these in harmony and under the control of the neural subsystem are of vital importance for a stable spine.

Physiological motion of the lumbar spine

Movement of the spine occurs within specific limits in each of 3 planes and with different level and rates on every segment (6, 7). All intervertebral motion performed within physiological limits from the neutral position in the normal spine is defined as the "Range of Motion". This physiological motion range is divided into 2 parts by Panjabi (Figure 2).

- 1) Neutral Zone: It is the region where motion starts in the spine and encounters minimum resistance. Motion in this region encounters resistance from ligaments and the resistance is at the lowest level.
- 2) Elastic Zone: It is the motion region that starts in final point of motion in neutral region and continues till the physiological end point. In contrast with neutral region

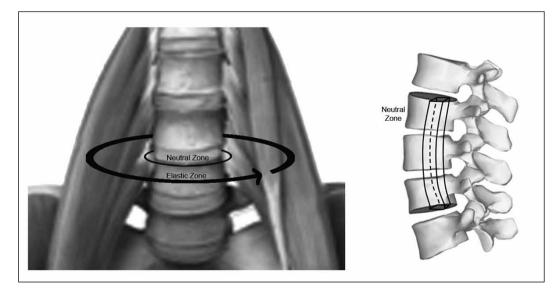

Figure 2: A schematic view of the *Neutral Zone* in which the movement begins with little resistance, and the *Elastic Zone* where the rest of the movement occurs against high resistance. Total movement in these 2 regions together forms the Range of Motion. the motion in this region is performed against a high resistance.

The sum of the motions performed by these two regions is defined as total physiological ROM. When a small amount of load is applied on the spine, the first motion starts in the more flexible neutral zone with minimal resistance. When the load increases, the limit in the neutral zone is exceeded and the motion against the resistance continues in the elastic zone (11).

Panjabi stated that active, passive and neural control systems defined by him provide stability by controlling ROM through neutral zone and elastic zone. The active subsystem consisting of muscles and tendons provides control in the neutral zone, the starting point of the motion and where the resistance is minimal. However, the passive subsystem that consists of bones and ligaments controls the less flexible elastic zone where the resistance is higher.

Panjabi described an analogy named "a ball in a bowl" for the purpose of visualization of the neutral zone and loaddisplacement curve (7). A ball moves easily in the bottom of the bowl (neutral zone). However, more power is needed for further movements in the steeper sides of the bowl. In a deeper bowl like a wine glass, the neutral zone is decreased and this represents a stabilized pain-free spine. However, in a shallow bowl like a soup plate, neutral zone is enlarged, the ball moves more and this represents an unstable painful spine (Figure 3).

DEFINITION and CLASSIFICATION of SEGMENTAL INSTABILITY

Panjabi defined segmental instability as "extension of the neutral region that cannot be held at physiological limits when a problem occurs in sub-systems that provide the stability in the spine". Extension in neutral region causes an increase in motion flexibility (ROM), occurrence of movements above normal limits in the segment and instability.

Frymoyer et al. defined instability as "pain and deformity development following normally tolerable load after a decrease in the stiffness of the spine and development of a more elastic one" (12).

Segmental instability is defined by AAOS (American Academy of Orthopedic Surgeons) as "development of motion above normal when there is any load on the spine".

The neutral region is the area where motion develops with more elastic and minimal resistance. Motion meets more resistance in elastic region. When there is an enlargement in the neutral region, the spine becomes ready for more and easier motion after the load. Cholewicki and McGill report that neutral region is the most sensitive region to instability in lumbar spine and point out that when there is muscle weakness there is especially a possibility of instability even at small load (13). As a result of various in vitro studies it is reported that the detection of enlargement only in the neutral zone is a more important finding than an increase in total Range of Motion (ROM) for diagnosis of segmental instability (7, 11, 14).

As a result of in vitro and in vivo studies, segmental instability can be defined as "expansion of the motion in the segment that does not remain in the limits due to problems developed in the stabilizing subsystems of the spine". When anatomic or physiological pathologies related to the vertebral corpus, intervertebral disc, facet joints, ligaments or muscles occur, the subsystems cannot perform their normal stabilization tasks and instability develops in neutral zone following the enlargement of this region. The motion limiting capacity decreases following the changes in structures that keep the spine stable and the lumbar segment can move outside normal physiological limits.

Frymoyer defined instability under two groups; primary and secondary. The situation that develops following degenerative disc disorder and spondylosis is defined as primary instability, and the one that develops following surgery is called as secondary stability (12, 15). Lumbar segmental instability is divided into 2 groups by Benzel; acute and chronic (16). Acute instability is divided into 2 sub-groups: overt and limited. Acute instability is a situation that is encountered in patients with damage in their spine anatomy and that develops generally after trauma, tumor, infection or surgery.

Glacial instability, a subtype of chronic instability is a pathology that progresses and develops rather slowly over time (16). The development of the degeneration or deformity is very slow; progressive kyphotic, scoliotic or translational deformities can develop like an iceberg movement in months and years.

Dysfunctional segmental motion is another chronic instability discussed and defined by Benzel. This situation is defined as "mechanical instability" in some literatures. As in glacial instability, it does not result in significant deformity and there is no important disability in the entire spine segment. It is a chronic instability situation characterized by the occurrence of excessive motion in the segment following the development of excessive motion after a degenerative course in intervertebral disc and bone structure. Although it can be called chronic lumbar instability, lumbar segmental instability, mechanical instability, dysfunctional segmental motion, degenerative lumbar instability and primary instability, the basis is biomechanically, anatomically and physiopathologically the same.

Degenerative progression and chronic lumbar segmental instability

As it is well known, the lumbar spine carries a rather high load. During axial load on the healthy spine, 80% of the load is carried by the disc and 20% by facet joints. Ligaments provide the stability of the segment and prevent excessive movements. A degenerative course in the lumbar region first starts in the disc tissue. Proteoglycan, water and collagen levels decrease progressively and the disc becomes a more fibrotic and less elastic structure. Weakening and tearing in annulus causes advanced problems in the load carrying capacity of the disc tissue. Degeneration course accelerates with decrease in disc height and absence of rehydration when the load is removed. Similarly, endplate structures are affected and disc diffusion is decreased due to generated sclerosis. Nutrition of disc tissue is disturbed during this course and some catabolic product such as lactic acid cannot be discarded and tey accumulate in the disc (1, 17).

When a decrease in the disc height occurs, the load on facet joints increases, and degeneration and deformation start in facet joints. Spinal stenosis, foraminal narrowing, ligamentum flavum hypertrophy, loosening in ligaments and compression

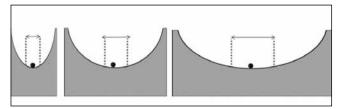

Figure 3: The ball moves easily against minimal resistance in the bottom of the bowl (Neutral Zone), and moves against high resistance and needs more power at the lateral part of the bowl (Elastic Zone). The movement of the ball is limited when the bottom of the bowl is narrow, representing a small Neutral Zone (stable spine). When the base of the bowl is large, this represents an enlarged Neutral Zone (unstable spine). Adapted from the description by Panjabi MM (7).

to neural structures related to hypertrophic facet or herniated disc occurs. (18-20). As a result, the spinal segment loses its stable structure and instability develops during both physiological and excessive loading (21).

Instability that develops during disc degeneration is investigated by Kirkaldy-Willis in 3 clinical and biomechanical phases: dysfunction, instability and stabilization (22). The first phase, defined as the temporary dysfunction phase, is described with degeneration in disc, ligaments and facet joints. In the second phase, instability develops following the decrease in disc height, loosening of ligaments and facet degeneration (Figure 4). In the third phase restabilization starts and ROM decreases extensively following hypertrophic facet joints, collapsed intervertebral disc and osteophytes (20, 23, 24). Many subsequent cadaver studies and clinical researches presented supporting this defined degenerative process (23-29).

CLINICAL FINDINGS and DIAGNOSTIC METHODS

In patients with lumbar segmental instability, the correlation of clinical and radiological findings is very important for both correct diagnosis and treatment planning. Leone et al. emphasise the importance of complaints like long termduration of recurrent back pain, worsening with time and increased pain with mechanical stress while decreasing with rest (1).

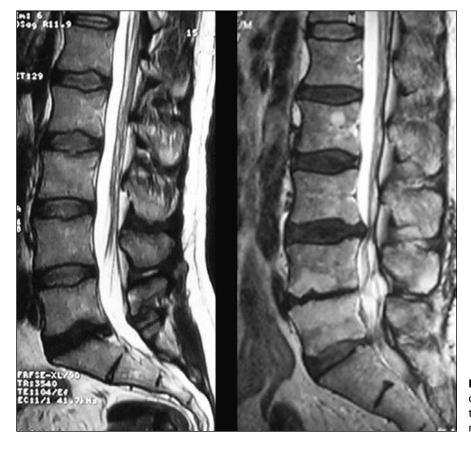

Figure 4: At the second stage of disc degeneration, instability develops and the third stage ends with fusion and restabilization.

Biely et al. reported that back pain increased with sudden motion that worsened gradually and presented as several recurrent attacks was the most commonly encountered symptoms in segmental instability (10). Moreover, the pain becomes a chronic situation in a long period and difficulty in sitting without support, temporary recovery with corset, sudden and immense pain following some movements define as important symptoms and signs. Findings such as muscle spasm, posture impairment, and difficulty to obtain neutral position are observed during examination of the patients. They also stated the importance of recurrent and long term lumbar pain attacks and an increase with mechanical stress and decrease with rest in pain.

Kotilainen underlined 3 criteria for the diagnosis of lumbar instability: sudden and intense pain when lowering the leg during flat leg stretching test and when turning to neutral position during kneeling down and feeling of space in the waist together with basophobia during movement while standing (30).

Radiological investigations

X-Ray: Radiological findings required for the diagnosis of spinal instability are first defined by Knutson (31). Some features detected with neutral radiographs can accepted as indirect findings with regards to instability. Narrowing in disc space, vertebra endplate sclerosis, osteophyte development, bone spur structures and vacuum phenomenon are findings observed in radiography, but they are not important on their own.

Functional radiographs are obtained in the sagittal plane in the neutral state and by applying flexion, extension or additionally axial traction and compression. Pitkonen et al stated that the application of traction and compression did not have any additional benefits for the diagnosis with the results obtained from 306 patients with clinical instability (32).

The question of debate is to whether to perform flexion and extension graphies, which are the most commonly performed examinations because they are cheap and can be performed everywhere, while the patient is standing or in the lateral decubitus position. During imaging in the standing position, movement in the vertebra can be limited by both intense pain and also muscle spasm and instability may not be detected (22, 33). The real motion of the spine may also not be reflected on film because the load on the spine is eliminated during the image taken while lying down (33-36).

Functional images present 4 direct findings in patients with lumbar segmental instability (Figure 5).

- 1) Forward translation
- 2) Backward translation
- 3) Angular instability
- 4) Rotating axial translation, double contour (abnormal axial rotation)

Specificity and accuracy of the findings obtained through neutral or functional graphs are matter of debate. Problems such as patient position, equipment quality, angle changes during graphs, and the fact that pain and muscle spasm limit the real instability motion should not be forgotten. Detection of 1-4 mm or 3-15% of vertebra length sagittal translation mistakes during measurements are reported in the literature (8, 25, 37-39). Hayes reported above 3 mm translation in 42% of asymptomatic patients without lumbar pain (14, 40). Breen et al. reported that the measurements performed using "guantitative fluoroscopy" technique are more compatible with the clinical picture and the error rate is lower because there could be incorrect evaluations related to various factors (41). Although various translations and angle ratios are reported, the presence of 3 mm or above translations in neutral graph and detection of 3 mm or above translation and 10[°] angulation in dynamic graphs are radiologically regarded as instability criteria (14, 32, 42, 43).

Computerized Tomography (CT): Shows indirect instability findings such as disc degeneration, endplate sclerosis, vacuum phenomenon and facet joint degeneration more accurately than radiographs. Scans through facet joints are displayed during the motion performed with the patient in the lumbar region and used as functional CT in showing abnormal motion or tearing in facet joints.

Magnetic Resonance Imaging (MRI): Disc degeneration, fusion in facet joint, annular tearing and Modic changes can be displayed using MRI (1,8,44,45). Dynamic MRI helps to monitorize excessive motion in lumbar segment (46, 47). Findings regarding the instability may be obtained with MRI taken in the sitting, prone and standing positions with flexion-extension and loading.

Treatment methods in lumbar segmental instability

Although several methods are used in the treatment of lumbar segmental instability, no consensus has been reached yet regarding the treatment or the diagnosis. Recurrent and increasingly worsening pain is the most important complaint in great majority of the patients, and medical or surgical treatment methods that enable patients to perform their daily normal life activities should be used.

Exercise programs and conservative treatment methods such as patient training programs in order to provide the required information to protect spine health are used in the early period and in those with less severe complaints (14, 48). Avoiding movements that cause excessive load on spine, and teaching basic points such as the posture and life style are important for the stability as the most essential patient training methods.

Stability of the spine is aimed by strengthening abdomen muscles, lumbar extensor muscles such as erector spinae, and segmental muscles such multifidus with physical therapy (10, 14, 49). Surgical treatment is performed when patients with chronic segmental instability do not benefit from conservative treatment. Since the purpose is to prevent excessive motion, fusion methods are the most frequently used ones. Many studies have shown that fusion surgery, used very commonly until quite recently, did not provide the expected successful clinical results (21, 48, 50, 51).

When a mobile segment becomes motionless with fusion surgery, important changes occur in the biomechanics of the spine and new problems arise with degenerations in the upper and lower parts of the segment that was subject to the surgery. Rham and Hall (52), and Lehmann et al. (53) reported that adjacent segment disorder developed in patients within 5 years after fusion surgery respectively with high rates such as 30% and 45%.

Another problem that can be encountered after fusion is the development of pseudoarthrosis. Pseudoarthrosis that can appear months or years after surgical intervention is an important complication that can disrupt daily life activities in patients with severe pain.

It is known that physiopathological changes following intervertebral disc degeneration cause instability by impairing the structure of functional segmental unit. When motion is prevented by applying fusion to a segment with excessive motion secondary to degeneration course, the same physiopathological process continues on lower and upper segments in a more rapid way and the patient requires a second surgical intervention due to severe pain after adjacent segment disorder. We should remember that biomechanical characteristics of other segments are not healthy as well. Thus, after fusion surgery for one unstable segment, there is a high risk of pseudoarthrosis or adjacent segment disease in other segments in this degenerated spine. Revision surgery is required because the clinical picture is as bad, at times even worse than pre-surgery in those patients.

Physiological methods have been used mainly instead of fusion for spine biomechanics in recent years. Posterior dynamic stabilization systems are the most commonly used methods that yield the most successful results. The purpose of the performed instrumentation is to stabilize the spine, to prevent excessive motion and to allow the motion in the functional segment to a certain extent. Thus while stabilization is achieved, risks such as adjacent segment disorder and pseudoarthrosis are eliminated (21, 48, 54, 55).

It is reported in many literature studies that clinical results of patients to whom dynamic stabilization are applied, are much better than those to whom fusion surgery were applied and ratio of the complications encountered are much less (56-60).

It is known that recovery in disc tissue and annular tears, and development of rehydration in the disc may be detected after posterior dynamic stabilization in patients with segmental instability (Figure 6). Recovery of the impaired is an important finding shows that the posterior dynamic stabilization preserves normal physiology and biomechanics of the spine. The fact that some patients where the neutral region has expanded and instability has developed after degeneration have experienced cessation of this course and even recovery is an encouraging indicator for using dynamic systems in the treatment of lumbar segmental instability.

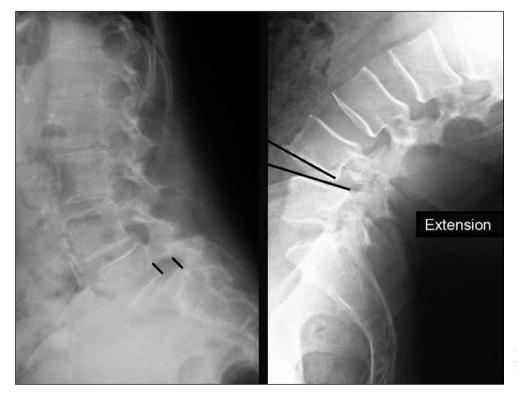

Figure 5: Measurements of functional X-ray studies disclose anterior or posterior translation and angulation of vertebra.

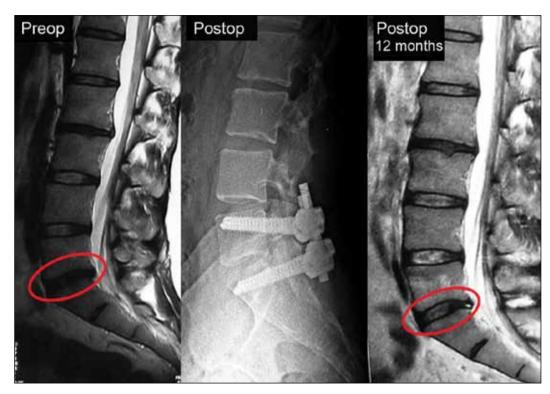

Figure 6: MRI scans show the rehydration and healing of the disc tissue after dynamic posterior instrumentation in a patient with segmental instability.

REFERENCES

- Agazzi S, Reverdin A, May D: Posterior lumbar interbody fusion with cages: An independent review of 71 cases. J Neurosurg 91:186–192, 1999
- 2. Alam A: Radiological evaluation of lumbar intervertebral instability. Ind J Aerospace 46(2):48-53, 2002
- 3. Arlet V, Aebi M: Junctional spinal disorders in operated spinal deformities. Eur Spine Journal 22: 276-295, 2013
- Axelsson P, Karlsson BS: Intervertebral mobility in the progressive degenerative process: A radiostereometric analysis. Eur Spine J 13:567–572, 2004
- 5. Benzel EC: Biomechanics of spine stabilization. Benzel EC (ed), NewYork: Thieme, 2001:29-45
- Biely S, Smith S, Silfies S: Clinical instability of the lumbar spine: Diagnosis and intervention. Orthopaedic Practice 18(3):11-18, 2006
- Bozkus H: Dejeneratif omurganın biyomekaniği ve segmentalmultisegmental instabilite. Ozer AF (ed), Lomber Dejeneratif Disk Hastalığı ve Dinamik Stabilizasyon. American Hospital Publications, 2011
- Breen AC, Teyhen DS, Mellor FE, Breen AC, Wong KWN, Deitz A: Measurement of intervertebral motion using quantitative fluoroscopy: Report of an international forum and proposal for use in the assessment of degenerative disc disease in the lumbar spine. Advances in Orthopedics 2012, Article ID 802350

- Cansever T, Civelek E, Kabatas S, Yılmaz C, Caner H, Altinors MN: Dysfunctional segmental motion treated with dynamic stabilization in the lumbar spine. World Neurosurgery 75: 5–6; 743–749, 2011
- Cholewicke J, McGill S: Mechanical stability of the in vivo lumbar spine: Implications for injury and chronic low back pain. Clinical Biomechanics 11(1):1-15,1996
- Dupuis PR, Yong-Hing K, Cassidy JD, Kirkaldy-Willis WH: Radiological diagnosis of degenerative lumbar spinal instability. Spine 10: 262–266,1985
- Duvorak J, Panjabi MM, Novotny JE, Chang DG, Grob D: Clinical validation of functional flexion-extension roentgenograms of the lumbar spine. Spine 16:943-950,1991
- Farfan HF, Cossette JW, Robertson GH, Wells RV, Kraus H: The effects of torsion on the lumbar intervertebral joints: The role of torsion in the production of disc degeneration. J Bone Joint Surg Am 52: 468–497, 1970
- 14. Friberg O: Lumbar instability: A dynamic approach by traction-compression radiography. Spine 12: 119–120,1987
- 15. Fritz JM, Erhard RE, Hagen BF: Segmental instability of the lumbar spine. Phys Ther 78(8):889-896, 1998
- 16. Fritzell P, Hagg O, Wessberg P, Nordwall A, Swedish lumbar spine study group: Chronic low back pain and fusion: A comparison of three surgical techniques: A prospective multicenter randomized study from the Swedish lumbar spine study group. Spine 27:1131–1141, 2002
- 17. Frymoyer JW, Akeson W, Brandt K, et al: Clinical perspectives. In: Frymoyer JW, Gordon SL (eds), New perspectives on low back pain. Rosemont III: American Academy of Orthopaedic Surgeons, 1989:217-248

- Frymoyer JW, Selby DK: Segmental instability: Rationale for treatment. Spine 10:280-286, 1985
- Fujiwara A, LimTH, An HS, et al: The effect of disc degeneration and facet joint osteoarthritis on the segmental flexibility of the lumbar spine. Spine 25: 3036–3044, 2000
- 20. Fujiwara A, Tamai K, An HS, et al: The relationship between disc degeneration, facet joint osteoarthritis and stability of the degenerative lumbar spine. J Spinal Disord 13: 444–450, 2000
- 21. Galante JO: Tensile properties of the human lumbar anulus fibrosus. Acta Orthop Scand 100:1, 1967
- 22. Graf H: Lumbar instability: Surgical management without fusion. Rachis 2:123-129, 1992
- 23. Ha KY, Seo JY, Kwon SE: Posterior dynamic stabilization in the treatment of degenerative lumbar stenosis: Validity of its rationale. Journal of Neurosurgery Spine 18:24-31, 2013
- 24. Haher TR, O'Brien M, Dryer JW, Nucci R, Zipnick R, Leone DJ: The role of the facet joints in spinal stability: Identification of alternative paths of loading. Spine 19:2667–2670, 1994
- Hasegawa K, Kitahara K, Hara T, Takano K, Shimoda H: Biomechanical evaluation of segmental instability in degenerative lumbar spondylolisthesis. Eur Spine J 18:465-470, 2009
- Hayes MA, Howard TC, Gruel CR, Kopta JA: Roentgenographic evaluation of lumbar spine flexion-extension in asymptomatic individuals. Spine 14:327-331, 1989
- Iguchi T, Ozaki T, Chin T, Tsumura N, Kanemura A, Kasahara K, Kuroda R, Doita M, Nishida K: Intimate relationship between instability and degenerative signs at L4/5 segment examined by flexion-extension radiography. Eur Spine J 20(8): 1349-1354, 2011
- 28. Inoue N, Espinoza Orías AA: Biomechanics of intervertebral disk degeneration. Orthop Clin North Am 42(4):487-499, 2011
- 29. Kaner T, Sasani M, Oktenoglu T, et al: Dynamic stabilization of the spine: A new classification system. Turk Neurosurg 20:205-215, 2010
- Kettler A, Rohlmann F, Ring C, Mack C, Wilke HJ: Do early stages of lumbar intervertebral disc degeneration really cause instability? Evaluation of an in vitro database. Eur Spine J 20:578-584, 2011
- 31. Kirkaldy-Willis WH, Farfan HF: Instability of the lumbar spine. Clin Orthop Relat Res 165: 110–123, 1982
- 32. Knutson F: The instability associated with disk degeneration in the lumbar spine. Acta Radiol 25:593-609, 1944
- Kong MH, Hymanson HJ, Song KY, Chin DK, Cho YE, Yoon do H, et al: Kinetic magnetic resonance imaging analysis of abnormal segmental motion of the functional spine unit. J Neurosurg 10:357-365, 2009
- Kotilainen E: Long term outcome of patients suffering from clinical instability after microsurgical treatment of lumbar disc herniation. Acta Neuroschir (Wien) 140(2):120-125, 1998
- 35. Kumar SP: Efficacy of segmental stabilization exercise for lumbar segmental instability in patients with mechanical low back pain: A randomized placebo controlled crossover study. N Am J Med Sci 3(10):456-461, 2011

- Lattig F, Fekete TF, Grob D, Kleinstück FS, Jeszenszky D, Mannion AF: Lumbar facet joint effusion in MRI: A sign of instability in degenerative spondylolisthesis? Eur Spine J 21(2):276-281, 2012
- 37. Lavelle WF, Marawar S, Bell G: Degenerative lumbar instability. Semin Spine Surg 25:92-99, 2013
- Lehmann TR, Spratt KF, Tozzi JE, Weinstein JN, Reinarz SJ, el-Khoury GY, Colby H: Long-term follow-up of lower lumbar fusion patients. Spine 12(2):97-104, 1987
- Leone A, Guglielmi G, Cassar-Pullicino VN, Bonomo L: Lumbar intervertebral instability: A review. Radiology 245(1):62-77, 2007
- 40. Lowe RW, Hayes TD, Kaye J, Bagg RJ, Luekens CA: Standing roentgenograms in spondylolisthesis. Clin Orthop Relat Res 117: 80–84,1976
- 41. Murata M, Morio Y, Kuranobu K: Lumbar disc degeneration and segmental instability: A comparison of magnetic resonance imaging and plain radiographs of patients with low back pain. Arch Orthop Trauma Surg 113: 297–301,1994
- 42. Oktenoglu T, Ozer AF, Sasani M, Ataker Y, Gomleksiz C, Celebi I: Posterior transpedicular dynamic stabilization versus total disc replacement in the treatment of lumbar painful degenerative disc disease: A comparison of clinical results. Adv Orthop 2013(2013):874090, 2013
- 43. Ozer AF, Crawford NR, Sasani M, et al: Dynamic lumbar pedicle screw-rod stabilization: Two year follow-up and comparison with fusion. Open Orthop 4:137-141, 2010
- 44. Panjabi M, Chang D, Dvorak J: An analysis of errors in kinematic parameters associated with in vivo functional radiographs. Spine (Phila Pa 1976) 17:200, 1992
- Panjabi MM, Goel VK, Takata K: Physiologic strains in the lumbar spinal ligaments: An in vitro biomechanical study. Spine 7: 192–203, 1982
- 46. Panjabi MM: The stabilizing system of the spine. II. Neutral zone and instability hypothesis. J Spinal Disord 5: 390–396, 1992
- 47. Panjabi MM: Clinical spinal instability and low back pain. J Electromyogr Kinesiol 13:371-379, 2003
- Pitkanen M, Manninen HI, Lindgrer KA, Turunen M, Airaksinen O: Limited usefulness of traction-compression films in the radiographic diagnosis of lumbar spinal instability: Comparison with flexion-extension films. Spine 22: 193–197, 1997
- 49. Powers CM, Kulig K, Harrison J, Bergman G: Segmental mobility of the lumbar spine during a posterior to anterior mobilization: Assesment using dynamic MRI. Clinicl Biomechanics 18:80-83, 2003
- 50. Putzier M, Schneider SV, Funk JF, et al: The surgical treatment of the lumbar disc prolapse. Nucleotomy with additional transpedicular dynamic stabilization versus nucleotomy alone. Spine 30: 109-114, 2005
- Rahm MD, Hall BB: Adjacent segment degeneration after lumbar fusion with instrumentation: A retrorespective study: J spinal Dis 9(5):392-400,1996

- 52. Rodrigues LF, Voloch P, Cavallari F: Nonfusion techniques for degenerative lumbar diseases treatment. Yoshihito Sakai (ed), Low Back Pain Pathogenesis and Treatment, 2012
- 53. Saraste H, Brostrom LA, Aparisi T, et al: Radiographic measurement of the lumbar spine. A clinical and experimental study in man. Spine (Phila Pa 1976) 10:236, 1985
- 54. Shaffer WO, Spratt KF, Weinstein J, et al: 1990 Volvo Award in clinical sciences. The consistency and accuracy of roentgenograms for measuring sagittal translation in the lumbar vertebral motion segment. An experimental model. Spine (Phila Pa 1976) 15:741, 1990
- 55. Sharma M, Langrana NA, Rodriguez J: Role of ligaments and facets in lumbar spinal stability. Spine 20:887–900, 1995
- Silvestre MD, Lolli F, Bakalouidis G, Parisini P: Dynamic stabilization for degenerative lumbar scoliosis in elderly patients. Spine 35:227-234, 2010
- 57. Smit TH, van Tunen MS, van der Veen AJ, Kingma I, van Dieën JH: Quantifying intervertebral disc mechanics: A new definition of the neutral zone. BMC Musculoskelet Disord 12:38,2011
- Soini J, Antti-Poika I, Tallroth K, Konttinen YT, Honkanen V, Santavirta S: Disc degeneration and angular movement of the lumbar spine comparative study using plain and flexionextension radiography and discography. J Spinal Disord 4: 183–187,1991

- Solmaz B, Aydin AL, Gomleksiz C, Ataker Y, Sasani M, Oktenoglu T, Ozer AF: Skipping posterior dynamic transpedicular stabilization for distant segment degenerative disease. Adv Orthop 2012(2012):496817
- 60. Stoll TM, Dubois G, Schwarzenbach O: The dynamic neutralization system for the spine: A multi-center study of a novel non-fusion system. Eur Spine J 11:170-178, 2002
- 61. Tanaka N, An HS, Lim TH, Fujiwara A, Jeon CH, Haughton VM: The relationship between disc degeneration and flexibility of the lumbar spine. Spine J 1:47-56, 2001
- 62. Weiler PJ, Eng P, King GJ, Gerzbein SD: Analysis of sagittal plane instability of the lumbar spine in vivo. Spine 15: 1300–1306, 1990
- 63. Wood KB, Popp CA, Transfeldt EE, Geissele AE: Radiographic evaluation of instability in spondylolisthesis. Spine 19: 1697–1703, 1994
- 64. Yue JJ, Timm JP, Panjabi MM, Jaramillo-de la Torre: Clinical application of the Panjabi neutral zone hypothesis: The Stabilimax NZ posterior lumbar dynamic stabilization system. J Neurosurg Focus 22(1):E12, 2007