Received: 23.08.2010 / **Accepted:** 23.09.2010 **DOI:** 10.5137/1019-5149.JTN.3567-10.0

Thoracic Meningioma Masquerading as Chronic Abdominal Pain

Kronik Abdominal Ağrı İzlenimi Veren Torasik Menenjiyom

Mark LYONS¹, Elizabeth WINDGASSEN², Carolyn KINNEY³, Daniel JOHNSON⁴, Barry BIRCH¹, Orland BOUCHER¹

¹Mayo Clinic Arizona, Department of Neurological Surgery, Phoenix/AZ, USA

²Mayo Clinic Arizona, Department of Internal Medicine, Phoenix/AZ, USA

³Mayo Clinic Arizona, Department of Physical Medicine and Rehabilitation, Phoenix/AZ, USA

⁴Mayo Clinic Arizona, Department of General Surgery, Phoenix/AZ, USA

Correspondence address: Mark LYONS / E-mail: lyons.mark2@mayo.edu

ABSTRACT

Chronic abdominal pain without a structural or metabolic gastroenterological etiology can be extremely challenging to diagnose. Patients presenting with an associated radicular pattern of pain may alert the clinician to a possible structural neurological cause of the symptoms. We present the case of a 70-year-old woman who presented to our institution with an 18-month history of right upper quadrant abdominal pain. She had no associated symptoms or provoking factors. She underwent an extensive gastroenterology evaluation, including colonoscopy that was unrevealing. Ultrasound demonstrated gallstones and she was evaluated for cholecystectomy. She subsequently developed right costal margin pain. Her symptoms remained stable over the course of the next year. Follow-up general surgical evaluation was still unconvincing that the gallstones were the etiology of her symptoms. A thoracic spinal MR demonstrated a large intradural extramedullary mass at T8. The patient's neurological exam was normal. She underwent a thoracic laminectomy and resection of meningioma with intraoperative electrophysiological monitoring. Her abdominal pain resolved. Patients can present with months to years of elusive abdominal symptoms only to be eventually found to be harboring an undiagnosed spinal tumor. We discuss the case and review the literature reports of spinal tumors masquerading as chronic abdominal pain.

KEYWORDS: Thoracic meningioma, Spinal cord, Abdominal pain

ÖZ

Yapısal veya metabolik bir gastroenterolojik etiyoloji olmadan kronik abdominal ağrının tanısını koymak çok zor olabilir. İlişkili radiküler ağrı paterniyle gelen hastalar klinisyenin bu yakınmaların olası bir yapısal nörolojik nedeni olabileceği konusunda dikkatli olmasını sağlayabilir. Hastanemize 18 aydır sağ üst kadranda abdominal ağrı öyküsüyle gelen 70 yaşında bir kadın sunulmuştur. Herhangi bir ilişkili belirti veya uyarıcı faktör bulunmamıştır. Kolonoskopi dahil yapılan kapsamlı gantroenteroloji değerlendirmesinde pozitif bir bulgu saptanmamıştır. Ultrason safra taşları göstermiş ve hasta kolesistektomi açısından değerlendirilmiştir. Daha sonra sağ kosta kenarında ağrı gelişmiştir. Belirtileri sonraki yıl boyunca stabil olarak devam etmiştir. Takiplerde yapılan genel cerrahi değerlendirmesi halen belirtilerin nedeninin safra taşları olduğu konusunda inandırıcı bulunmamıştır. Yapılan torasik spinal MR T8 seviyesinde büyük bir intradural ekstramedüller kitle göstermiştir. Hastanın nörolojik muayenesi normaldir. İntraoperatif elektrofizyolojik izlemeyle birlikte torasik laminektomi ve menenjiyom rezeksiyonu yapılmıştır. Abdominal ağrı kaybolmuştur. Hastalar aylar veya yıllar süren şüpheli abdominal belirtilerle başvurup daha sonra tanı konmamış bir spinal tümörleri olduğu saptanabilir. Vakayı sunuyor ve kronik abdominal ağrı görünümü veren spinal tümörlerin literatür raporlarını gözden geçiriyoruz.

ANAHTAR SÖZCÜKLER: Torasik menenjiyom, Omurilik, Abdominal ağrı

INTRODUCTION

Reports of abdominal pain associated with intraspinal tumors are rare. However, patients presenting with chronic undiagnosed abdominal pain can be harboring an intraspinal tumor or other mass as the cause for their symptoms. These lesions can occur in all age groups (2,4,5,6,8,9). The majority are in the thoracic spine and representsapproximately 1% of all neurological tumors (13). Most of the tumors are benign. Physicians are alert to the possibility of an intraspinal process when patients present with back pain and neurological signs and symptoms consistent with myelopathy or radiculopathy

(7). However, patients presenting with unexplained abdominal pain and no neurological symptoms are uncommon and can be challenging to diagnose.

CASE REPORT

A 70-year-old woman presented to our institution with an 18-month history of right upper quadrant abdominal pain. She initially reported right upper quadrant pain that had been present for approximately three months prior to her original presentation. The symptoms were not associated with any nausea, vomiting, diarrhea or weight loss. She had

been followed for hyperplastic polyps for 12 years and had undergone multiple colonoscopies. These were mainly in the ascending and transverse colon. Previous resection of several of the polyps revealed hyperplasia. She had no complications from any of those procedures. On her routine follow up evaluation, she had noted the onset of the right upper quadrant pain. Imaging studies had demonstrated an asymptomatic gallstone five years earlier. She was referred for consideration of a cholecystectomy for her new symptoms. It was noted that her symptoms were constant and were not related to meals or other activity. She also related more recent episodic sharp pains from just below the breast to the right lower quadrant lasting 30 seconds with spontaneous relief. Continued observation was recommended due to the atypical nature of the symptoms.

The patient was carefully followed over the next 12 months. Imaging studies demonstrated the known gallstone without any change. Standard imaging for an abdominal source of pain would not likely identify a thoracic spinal cord lesion. A hepatobiliary iminodiacetic acid (HIDA) scan showed early visualization of the gallbladder during the first hour and unremarkable tracer transit. Her right upper quadrant pain continued to be episodic, although now with some radiation to the left side. Symptoms did improve with bowel movements. Given the concern that the gallstones were not the source of the pain, a magnetic resonance (MR) imaging studying of the thoracic spine was obtained revealing a large enhancing intradural extramedullary mass at T8 (Figures 1,2). The patient's neurological exam was essentially normal. She underwent a thoracic laminectomy and resection of a meningioma with intraoperative electrophysiological monitoring. She had some right lower extremity weakness immediately postoperatively which improved with therapy. Her abdominal pain resolved.

DISCUSSION

Abdominal pain associated with spinal pathology is more often reported in patients with neurological symptoms either at time of presentation or shortly thereafter (1,3,7,8,10,11,12,14). Spinal cord tumors associated with abdominal pain are rare, but occur in children and adults. In children, pain is a frequent presenting symptom of spinal cord tumors usually occurring over bony segments of the spine (1,3,5,14). However, some children can present with subacute abdominal pain without associated spinal pain (2,11,14). Robertson reported a child with chronic abdominal pain for several months originally diagnosed as irritable bowel syndrome who eventually underwent surgery for an intramedullary spinal cord neoplasm (14). Akiyama and colleagues noted a 15 year old girl with a nearly two year history of recurrent abdominal pain worse during the night and while supine (2). Eventually, she presented with progressive myelopathy and underwent a thoracic laminectomy with resection of an intradural extramedullary ependymoma. Following surgery, her abdominal pain completely resolved. Buck described the case of a 3-year-old female with a several week history of recurrent abdominal pain who underwent thorough gastrointestinal and urological evaluations. No structural pathology was identified and she was eventually diagnosed with functional abdominal pain. When the symptoms continued she

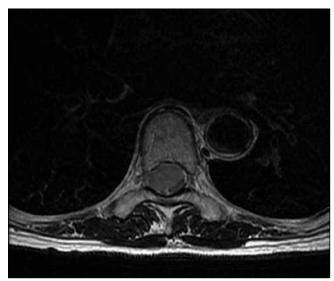

Figure 1: Sagittal T2-weighted MR demonstrating T8 intradural extramedullary mass.

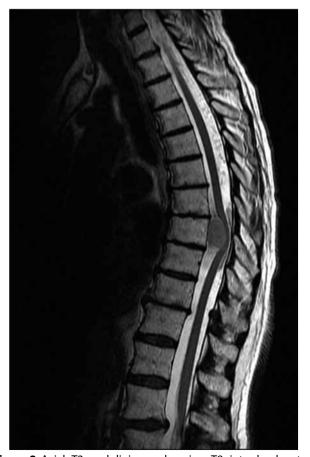

Figure 2: Axial T2 gadolinium-enhancing T8 intradural extramedullary mass. Note extensive compression of thoracic spinal cord in canal (approximately 5 o'clock).

underwent myelography which identified an intramedullary tumor. Surgical resection of a T5-T10 astrocytoma resulted in resolution of her pain (3).

Reports of adults presenting with undiagnosed abdominal pain and spinal neoplasms or abscesses often have associated neurological symptoms or back pain at the time of presentation (7,12,14). Cases of patients with chronic abdominal symptoms and no neurological symptoms at presentation are rare. Finstein and colleagues reported on a 71-year-old woman with a four-month history of right upper quadrant pain and extensive negative gastroenterology evaluation (9). Six months after her presentation she developed back pain without neurological symptoms and imaging demonstrated a destructive lesion in the mid-thoracic spinal column. A biopsy confirmed a malignant tumor and she underwent radiation treatment which resulted in improvement of her abdominal and back pain. A 43-year-old man with a two-year history of epigastric and diffuse osseous pain was found to be harboring a thoracic lipoma (6). Three years after surgical resection he remains pain free. The patient reported by Cox and Alter was a 30-year-old man with an eleven-month history of right flank and abdominal pain (4). An exhaustive workup failed to identify a gastroenterological etiology. An MR revealed an intradural extramedullary mass at T11-T12, which, at time of surgery, was found to be a schwannoma. Hershfield reported several different cases of abdominal pain, including nerve entrapment syndrome, diabetic neuropathy, linea alba hernia, idiopathic abdominal pain and a case of a spinal tumor (10). In the case of the spinal tumor, the patient presented with a two-year history of right upper abdominal pain with frequent radiation to the back. Multiple investigations failed to reveal a cause. The neurological evaluation revealed upper motor neuron signs and symptoms. The patient's symptoms resolved following resection of a T6-T9 malignant neurofibroma.

The vast majority of patients presenting with abdominal pain without a structural or metabolic etiology will not be harboring an undiagnosed spinal tumor. Often, these patients are referred to neurologists and neurosurgeons for inexplicable pain. As our case demonstrates, chronic abdominal pain with atypical features should alert the clinician to consider a structural neurological source for the patient's pain. A pain history that is inconsistent with gallbladder- or appendixrelated syndromes, along with radicular features, may be clues to the possibility of a neurological source of the pain (3,4). Our patient's chronic intermittent history made the diagnosis elusive. Patients with significant intraspinal lesions and no neurological symptoms can develop neurological symptoms rapidly (1,2,7,9,12). In our case, the mechanism for the radiating abdominal pain was most likely due to thoracic nerve root compression with resultant thoracic radiculopathy and spinothalamic tract injury.

CONCLUSIONS

This case of a thoracic meningioma as the etiology for an 18-month history of undiagnosed abdominal pain highlights the importance of the clinical history and the possibility of a structural neurological cause. Given the rarity of spinal neoplasms presenting with such a history, one should not conclude that all such patients need to undergo spinal axis imaging as part of the workup. Careful clinical analysis and selection are recommended before pursuing a neurological evaluation in chronic abdominal pain patients. However, awareness of atypical clinical features in the setting of a negative gastroenterological evaluation may prompt the neurologist or neurosurgeon to consider a structural neurological etiology, especially in younger children. Magnetic resonance imaging remains the most sensitive diagnostic imaging tool for identifying intraspinal tumors.

REFERENCES

- Aithala GR, Sztriha L, Amirlak I, Devadas K, Ohlsson I: Spinal arachnoid cyst with weakness in the limbs and abdominal pain. Pediatr Neurol 20:155-156, 1999
- Akiyama H, Tamura K, Takatsuka K, Kondo M: Spinal cord tumor appearing as unusual pain. Spine 19(12):1410-1412, 1994
- Buck E, Bodensteiner J: Thoracic cord tumor appearing as recurrent abdominal pain. Am J Dis Children 135(6):574-575, 1981
- Cox JM, Alter M: Schwannoma: Challenging diagnosis. J Manipulative Physiol Ther 24(8):526-528, 2001
- Drexler DL, Grill BB, Ashwal S: Spinal cord tumor-associated syrinx mimicking abdominal epilepsy: A rare cause of childhood abdominal pain. J Pediatr Gastroenterol Nut 9: 524-527, 1989
- Elefheriadis N, Papaloukas C, Elefheriadis D, Pistevou-Gompaki
 K: Upper gastrointestinal complaints as a consequence of thoracic spinal tumor. Acta Gastroenterol Belg 68(3):388-391, 2005
- Etus V, Akansel G, Ilbay K, Koc K, Ceylan S: Multiple sclerosis and coexisting intradural extramedullary spinal cord tumor: A case report. Neurol Sci 23:119-122, 2002
- 8. Fang SB, Hsiao CH, Tseng CL: Spinal Burkitt's lymphoma manifesting as nocturnal abdominal pain and constipation: A case report. Ann Tropical Paediat 23:215-219, 2003
- Finstein JL, Fox EJ, Chin K, Alvandi F: Abdominal pain in a 71-year-old woman. Clin Orthopaedics Rel Research 453: 341-347, 2006
- Hershfield NB: The abdominal wall. A frequently overlooked source of abdominal pain. J Clin Gastroenterol 14(3):199-202, 1992
- 11. Jooma R, Torrens MJ, Veerapen RJ, Griffith HB: Spinal disease presenting as acute abdominal pain: Report of two cases. Brit Med J 287:117-118, 1983
- 12. Lim EC, Seet RC: Abdominal pain from a thoracic epidural abscess. J Gen Intern Med 21:C8-10, 2006
- 13. McCormick PC, Post KD, Stein BM: Intradural extramedullary tumors in adults. Neurosurg Clin N Am 1:591-608, 1990
- 14. Robertson PL: Atypical presentation of spinal cord tumors in children. J Child Neurol 7(4):360-363, 1992