# Spinal Foraminal Arachnoid Cyst Associated With Lumbar Disc Herniation

# Lombar Disk Hernisi ile Birlikte Olan Spinal Foraminal Araknoid Kist

Doğa GÜRKANLAR Mehmet DANEYEMEZ Cem ATABEY İlker SOLMAZ Çağlar TEMİZ Serhat PUSAT

Department of Neurosurgery, Gülhane Military Medical Academy, Ankara, Turkey

# ABSTRACT

Lumbar spinal extradural arachnoid cysts are rare, expanding lesions and they commonly occur in the thoracic spine and lie posterolaterally. Their pathogenesis is still unclear and it is claimed that arachnoid cysts are the result of a widening of the septum posticum. The mechanism of cyst enlargement may be active CSF secretion from residual arachnoid matter or ball-valve effect. Congenital, hereditary, idiopathic, and inflammatory etiologies have been proposed. We report an extradural lumbar arachnoid cyst associated with a lumbar disc herniation. We only performed L1-2 discectomy and left L1-L2 foraminotomy to evaluate the role of disc herniation and spinal canal stenosis on the development of ball-valve effect which made the cyst enlarge.

**KEY WORDS:** Arachnoid cyst, lumbar spine, foraminal enlargement, disc herniation

# ÖΖ

Lomber spinal araknoid kistler genişleyici nadir lezyonlardır. Sıklıkla torasik bölgede ve posterolateral yerleşimlilerdir. Patogenezleri halen tam olarak açıklanabilmiş değildir ve araknoid kistlerin septum postikumun genişlemesi sonucu oluştuğu ifade edilmektedir. Kist genişlemesinin mekanizması rezidüel araknoidden aktif beyin omurilik sıvısı (BOS) sekresyonuna veya ball-valve etkisine bağlı olabilir. Konjenital, herediter, idiopatik ve inflamatuar etyolojiler sorumlu tutulmaktadır. Biz burada bir lumbar ekstradural araknoid kist ile lomber disk herniasyonunun birlikteliğini rapor ettik. Disk hemiasyonunun ve kanal daralmasının kistin genişlemesine neden olan ball-valve etkisinin gelişmesine olan etkisini değerlendirmek amacıyla sadece L1-L2 distektomi ve sol L1-L2 foraminotomi gerçekleştirdik.

**ANAHTAR SÖZCÜKLER:** Araknoid kist, lomber omurga, foraminal genişleme, disk herniasyonu

Received : 09.03.2005 Accepted : 02.05.2005

#### Correspondence address Doğa GÜRKANLAR

Gülhane Askeri Tıp Akademisi Beyin ve Sinir Cerrahisi AD 06018 Etlik-Ankara, Turkey GSM : +90 532 5013905 Fax : +90 312 3045300 E-mail: dgurkanlar@hotmail.com

# INTRODUCTION

Spinal extradural arachnoid cysts are uncommon lesions that can cause neurological symptoms when they become enlarged (1, 11, 15, 19). They either have no epithelial lining or may have an attenuated lining of arachnoid like cells (13). They are in communication with the subarachnoid space by a narrow neck (4, 12). Magnetic resonance imaging (MRI) is very effective for the diagnosis and followup (15). The etiology and pathogenesis is still controversial. Surgical intervention is indicated when there are progressive neurological symptoms.

We present a lumbar spinal foraminal arachnoid cyst associated with a lumbar disc herniation at the same level, presenting with radiculopathy and neurogenic claudication in spite of its small size.

## CASE REPORT

A 50-year-old man presented with a three-year history of low back and bilateral thigh pain, which had got worse especially on the left side during the last 6 months. He had also suffered from intermittent claudication for the last 3 months. His neurological examination revealed weakness of left hip adduction.

Plain x-ray films of the lumbar spine revealed enlargement of the left L1 foramen (Figure 1). MRI demonstrated a cystic lesion extending into the left L1 foramen, compressing the left L1 root and an extruded right L1-2 centrolateral intervertebral disc herniation displacing the thecal sac posteriorly (Figure 2).

We operated on the patient and performed L1-2 discectomy, left L1 hemipartial laminectomy and L1-L2 foraminotomy. He was free of pain after the operation.

## DISCUSSION

Spinal arachnoid cysts are rare expanding lesions; they arise from a congenital dural defect which allows the arachnoid membrane to herniate through the dura mater. The cyst has a pedicle which connects them to the subarachnoid space, located dorsally or along a root sleeve (4, 12). They commonly occur in the thoracic spine, less frequently in the lumbar region and lie posteriorly or posterolaterally within the spinal canal. Only a few extend into or through the neural foramen (8, 20). Perret believed arachnoid cysts to be the result of a widening of the septum posticum (14). This septum is a thin membrane partition in the upper dorsal thoracic spinal canal which divides the spinal

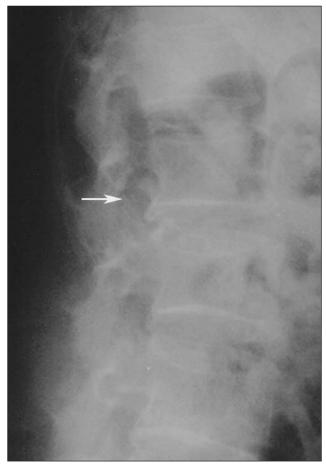

**Figure 1:** Plain x-ray film of the lumbar spine revealing enlargement of the left L1 foramen (white arrow).

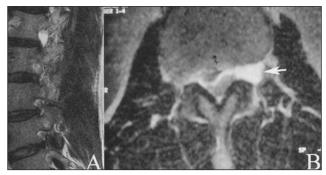

**Figure 2:** T2-weighted MRI revealing a cystic extradural lesion extending into the left L1 foramen, compressing the left L1 root (white arrow) (**A**) and an extruded right centrolateral L1-2 intervertebral disc herniation (**B**).

subarachnoid space longitudinally. This hypothesis accounts for the frequent occurrence of dorsal cysts. The mechanism of cyst enlargement may be active CSF secretion from residual arachnoid matter or ball-valve effect in which CSF enters the cyst and reflux is prevented at the neck of the diverticulum (3, 9, 10, 15, 16).

A spinal arachnoid cyst is often an incidental finding on imaging and patients are asymptomatic even if the cysts are large. Lumbar cysts typically exhibit lower back pain and radiculopathy with or without sensorimotor deficits. Symptoms can be intermittent or slowly progressive and can be aggravated by increasing intraspinal pressure (13).

Plain radiographs have not been proven to be useful in the diagnosis of spinal cysts except for indirect signs such as an enlarged spinal canal, bony erosions of the spine, slender pedicles, widened foramina or an increased interpedicular distance (1). MRI is the diagnostic procedure of choice for the detection of spinal arachnoid cysts. In all MRI sequences, the signal within the lesion is iso-intense to cerebrospinal fluid (CSF) (17, 18). Extradural CSFcontaining lesions are revealed by displacement of the subarachnoid space or extension of the cyst through one or several foramina (7). The widening of the spinal bony canal implies a slow-growing, space occupying intraspinal lesion. The associated dura defect appears to be the predisposing factor for an extradural arachnoid cyst. Such cysts may either be a congenital diverticulum of the dura mater or a herniation of the arachnoid membrane through a congenital defect in the dura (3, 5, 9).

The treatment of symptomatic lesions is believed to be the complete resection and excision of the cyst. Evacuation or aspiration of the cyst will result in only temporary improvement of the symptoms (2, 6, 7, 18).

Our case presented with radicular symptoms due to an arachnoid cyst extending through the L1-L2 foramen. There was also a L1-2 disc herniation associated with the cyst and this herniation developed lumbar canal stenosis causing neurogenic claudication. This herniation probably facilitated the occurrence of arachnoid cyst by increasing the CSF pressure and ball-valve effect. Although we only performed L1-2 discectomy and left L1-L2 foraminotomy, the neurological examination was unremarkable after the operation. We did not perform complete resection and excision of the arachnoid cyst to evaluate the role of disc herniation and stenosis on the development of the ball-valve effect, which made the cyst enlarge.

#### REFERENCES

- 1. Agnoli AL, Schoenmayr R, Laun A: Intraspinal arachnoid cysts. Acta Neurochir (Wien) 61: 291-302, 1982
- Alvisi C, Cerisoli M, Giulioni M, Guerra L: Long term results of surgically treated congenital intradural spinal arachnoid cysts. J Neurosurg 57: 849-852, 1982

- 3. Chang IC: Thoracic neurenteric cyst in a middle aged adult presenting with Brown-Sequard syndrome. Spine 28: E515-E518, 2003
- 4. Congia S, Corradu M, Tronci S, Nurchi G, Fiaschi A: Myelographic and MRI appearances of a thoracic spinal extradural arachnoid cyst of the spine with extra and intraspinal extension. Neuroradiology 34: 444-446, 1992
- DiScalafani A, Canale DJ: Communicating spinal arachnoid cysts. Diagnosis by delayed metrizamide computed tomography. Surg Neurol 23: 428-430, 1985
- Gindre-Barrucand T, Charleux F, Turjman F, Jouvet A, Confavreux C, Deruty R, Froment JC : Magnetic resonance imaging contribution to the diagnosis of spinal cord compression by a subdural arachnoid cyst. Neuroradiology 33: 87-89, 1991
- Kendall BE, Valentine AR, Keis B: Spinal arachnoid cyst. Clinical and radiological correlation with prognosis. Neuroradiology 22: 225-234, 1982
- Kim KS, Weinberg PE: Magnetic resonance imaging of a spinal extradural arachnoid cyst. Surg Neurol 26: 249-252, 1986
- Krings T, Lucas R, Reul J, Spetzger U, Reinges MHT, Gilsbach JM, Thron A: Diagnostic and therapeutic management of spinal arachnoid cysts. Acta Neurochir 143: 227-235, 2001
- Lee HJ, Cho DY: Symptomatic spinal intradural arachnoid cysts in the pediatric age group. Description of three new cases and review of the literature. Pediatr Neurosurg 35: 181-187, 2001
- 11. Myles LM, Gupta N, Armstrong D, Rutka JT: Multiple extradural arachnoid cysts as a cause of spinal cord compression in a child. J Neurosurg 91: 116-120, 1999
- Nabors MW, Pait TG, Byrd EB, Karim NO, Davis DO, Kobrine AI, Rizzoli HV: Updated assessment and current classification of meningeal cysts. J Neurosurg 68: 366-377, 1988
- Osenbach RK, Godersky JC, Traynelis VC, Schelper RD: Intradural extramedullary cysts of the spinal canal. Clinical presentation, radiographic diagnosis, and surgical management. Neurosurgery 30: 35-42, 1992
- Perret G, Green D, Keller J: Diagnosis and treatment of intradural arachnoid cysts of the thoracic spine. Radiology 79: 425-429, 1962
- Rabb CH, McComb JG, Raffel C, Kennedy JG: Spinal arachnoid cysts in the pediatric age group. An association with neural tube defects. J Neurosurg 77: 369-372, 1992
- Roher DC, Burchiel KJ, Grubeder DP: Intraspinal extradural meningeal cyst demonstrating ball-valve mechanism of formation. J Neurosurg 78: 122-125, 1993
- Silbergleit R, Brunberg JA, Patel SC, Mehta BA, Aravapalli SR: Imaging of spinal intradural arachnoid cysts: MRI myelography and CT. Neuroradiology 40: 664-668, 1998
- Spetzger U, Bertalanffy H, Huffmann B, Mayfrank L, Reul J, Gilsbach JM: Hemangioblastomas of spinal cord and the brainstem: Diagnostic and therapeutic features. Neurosurg Rev 19: 147-151, 1996
- Swamy KSN, Reddy AK, Srivastava VK, Das BS, Reddy GNN: Intraspinal arachnoid cysts. Clin Neurosurg 86:143-148, 1984
- 20. Wang MY, Levi ADO, Green BA: Intradural spinal arachnoid cysts in adults. Surg Neurol 60: 49-56, 2003