Bilateral Subdural Empyema Caused by Salmonella paratyphi A

Salmonella paratyphi A Etkenli İki Taraflı Subdural Ampiyem

Murat İmer, Sabahattin Çobanoğlu, Serap Karasalihoğlu

İstanbul University School of Medicine, Department of Neurosurgery (Mİ), İstanbul, Trakya University School of Medicine, Departments of Neurosurgery (SÇ, OŞ), and Pediatrics (SK), Edirne, Turkey

Abstract: A 13 month old girl with bilateral subdural empyema that was shown to be caused by Salmonella paratyphi A is presented. Twenty-four cases of subdural empyema caused by Salmonella species/strains are reported in literature. Subdural empyema that is caused by Salmonella paratyphi A has not been described previously. Treatment consists of surgical decompression by craniotomy and systemic antibiotics in this case.

Key Words: Craniotomy, Salmonella paratyphi A, subdural empyema.

Özet: Etken olarak Salmonella paratyphi A'nın üretildiği, iki taraflı subdural ampiyemi olan 13 aylık bir olgu sunuldu. Literatürde etkeninin Salmonella olduğu bildirilen 24 subdural ampiyem olgusu vardır. Ancak, Salmonella paratyphi A'nın neden olduğu subdural ampiyem olgusu bildirilmemiştir. Bu olguda, kraniyotomiyle cerrahi dekompresyon ve sistemik antibiyotik tedavisi şifa sağladı.

Anahtar Sözcükler: Kraniyotomi, Salmonella paratyphi A, subdural ampiyem

INTRODUCTION

Subdural empyema due to salmonellosis is an extreme type of infection of the central nervous system or its coverings. Twenty four cases with subdural empyema of any serotypes of Salmonella have been reported in literature so far (2, 3, 6, 7, 9). We present an unusual case of subdural empyema caused by Salmonella paratyphi A which is the first case as to our knowledge.

CASE REPORT

A 13 month old girl was admitted to our Outpatient Clinic with a 4-day history of irregular fever, poor feeding, irritability and vomiting. On examination she was conscious, interested in the environment, but was extremely irritable. The anterior fontanel was 3x3 cm in dimensions, and tense. Laboratory investigation revealed that hemoglobin level was 6.5 g/dl, and total white cell count was 20.3x10⁹/l with normal differential. Erythrocyte sedimentation rate was 55 mm in the first hour and 120 mm in the second hour. Blood and stool cultures were sterile. Widal test was negative. Contrast enhanced cranial CT showed bilateral fronto-temporal subdural collections with marked compression of bilateral frontal horns of the lateral ventricles (Figure 1). Immediately, aspiration under local anesthesia by 16 gauge needle was carried out, and 50 ml of pus was drained. Gram stain of the pus smear revealed polymorphonuclear

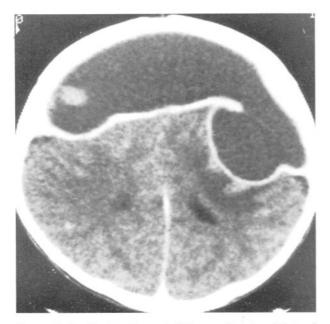

Figure 1. Contrast enhanced CT scan showing bilateral loculated subdural empyema.

leucocytes, and its culture showed Salmonella paratyphi A as the causative organism. The culture for anaerobic organisms was sterile. Antibiotic medication was started with ampisillin (50 mg/kg), and chloramphenicol (30 mg/kg) intravenously after the first drainage. Daily drainage of pus was continued for three days. Since tenseness of anterior fontanel and high fever continued the source of infection was removed by bilateral frontal craniotomy, the subdural collection of pus was totally drained, and the membranous structures were excised as much as possible. The patient recovered rapidly following the operation and was discharged 4 weeks after admission with a prescription of 4 weeks' antibiotic treatment.

At one and a half year's clinical and radiological (Figure 2) follow-up the patient did well, no neurological and infectious complications occured.

DISCUSSION

Salmonella may cause focal intracranial infection such as brain abscess, subdural empyema and epidural abscess (11). Subdural empyemas due to salmonellosis are extremely uncommon and reviewing of the literature related to this condition disclosed only 24 previously reported cases (2, 3, 6, 7, 9). Only four cases with bilateral empyema were found among these cases (7, 9). Our patient is the fifth case with bilateral subdural empyema.

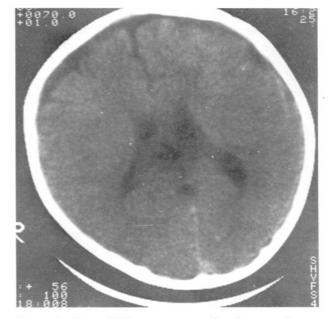

Figure 2. Control CT scan one year after the operation.

Salmonella typhi, S. typhi murium, S. enteritidis have been reported as infecting organisms previously (2, 6, 9). În our case, Salmonella paratyphi A was the causative organism, and it is the first report in literature.

Subdural infection may be occur after surgery, trauma, meningitis, paranasal sinusitis or it may be the manifestation of a hematogenous disease. The source of infection may remain unknown (5, 9, 11). Although the patient had a history of a minor head injury about one and a half month prior to admission it is improbable that the empyema is result of this event. Other than this there was no infectious diease in the family history at that period.

Prompt and effective treatment of cranial subdural empyema is essential. There are three basic principles in literature to treat cases with subdural empyema; early removal of the source of infection, drainage of subdural pus, and using the appropriate antibiotic medications (1). Delay in diagnosis and treatment is a major factor contributing to poor outcome in these cases (11). There is an extensive debate in literature concerning the correct mode of neurosurgical treatment; burr-hole drainage versus craniotomy (1, 4, 5, 10, 11). The advantages and disadvantages of both modes are reported extensively in literature (1, 4, 5, 10, 11). We share the same opinion with some authors that craniotomy may be appropriate for diffuse and very large

Turkish Neurosurgery 7: 36 - 38, 1997

collections of pus, whereas burr-hole drainage is more suitable for relatively small and well localized collections and in patients with poor clinical status (5, 8).

Correspondence: S. Murat İmer,

Istanbul University School of Medicine Department of Neurosurgery 34390 Çapa, İstanbul, Turkey Fax: (212) 534 0252

REFERENCES

- Bok A PL, Peter JC: Subdural empyema: burr-holes or craniotomy? A retrospective computerized tomography-era analysis of treatment in 90 cases. J Neurosurg 78: 574-578, 1993
- Grosinger L, Lauter CB: Salmonella subdural empyema in a patient with brain metastasis [letter]. Rev Infect Dis 8: 830-831, 1986
- 3. Hou JW, Teng RJ, Lee CY: Salmonella meningitis complicated with subdural empyema, brain abscess and purpura fulminans: report of one case. Acta Paediatr Sin 30: 408-413, 1989

- Keet PC: Cranial intradural abscess management of 641 patients during the 35 years from 1952 to 1986. Br J Neurosurg 4: 273-278, 1990
- Kraus WE, Mc Cormick PC: Infections of the dural spaces. Neurosurg Clin North Am 3: 421-433, 1992
- Mahapatra AK, Bhatia R: Salmonella intracerebral and subdural abscess-report of two cases. Postgrad Med J 63: 373-375, 1987
- Okudera H, Toba Y, Kyoshima K: Bilateral subdural empyema due to Salmonella enteritidis in an infant. Childs Nerv Syst 5: 45-46 1989
- Pathak A, Sharma BS, Mathuriya SN, Khosla VK, Khandelwal N, Kak VK: Controversies in the management of subdural empyema: A study of 41 cases with review of literature. Acta Neurochir (Wien) 102:25-32, 1990
- Rodriguez RE, Valero V, Watanakunakorn C: Salmonella focal intracranial infections: review of the world literature (1884-1984) and report of an unusual case. Rev Infect Dis 8: 31-41, 1986
- Shearman CP, Lees PD, Taylor JC: Subdural empyema: a rational management plan. The case against craniotomy. Br J Neurosurg 1:179-183, 1987
- Williams B: Subdural Empyema. Adv Tech Stand Neurosurg 9:133-170, 1983